## Introducing a New Integrated Workflow with EVAR ASSIST

Haulon S, Herault A, Spear R, Martin-Gonzalez T, Clough R, Azzaoui R, Sobocinski J

**Aortic Center, Lille, France** 

### Disclosures

Research support, Consulting
– Cook Medical, GE Healthcare

## Integrated EVAR workflow 3 levels of simplification

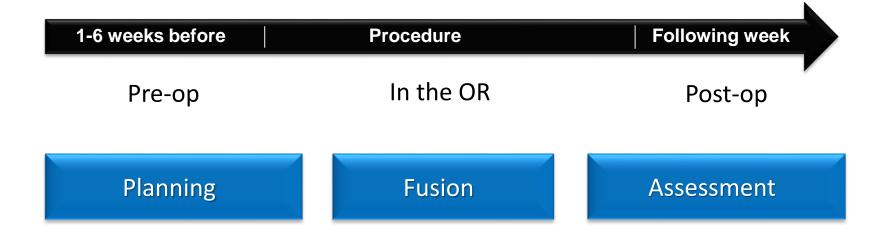

# Sizing and fusion preparation integrated into a planning software

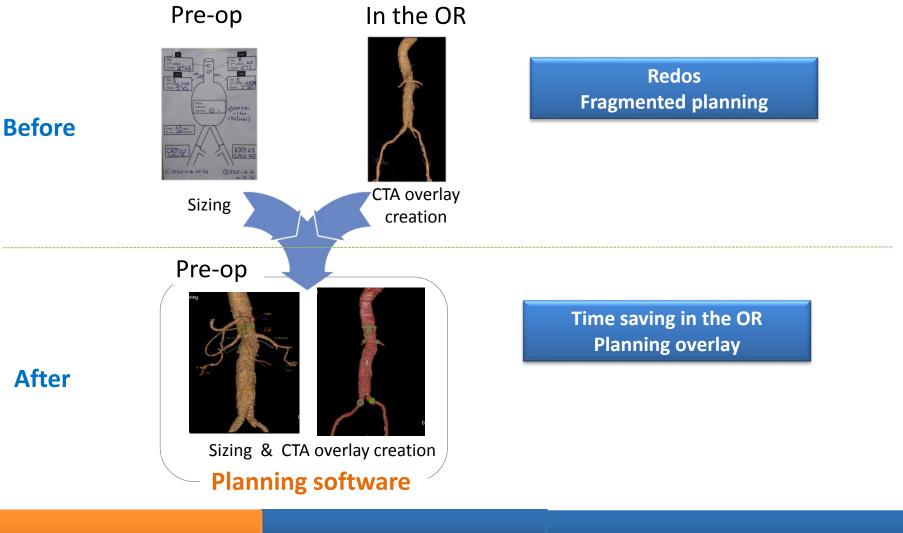

Planning

Fusion

#### **EVAR ASSIST... automatic segmentation**

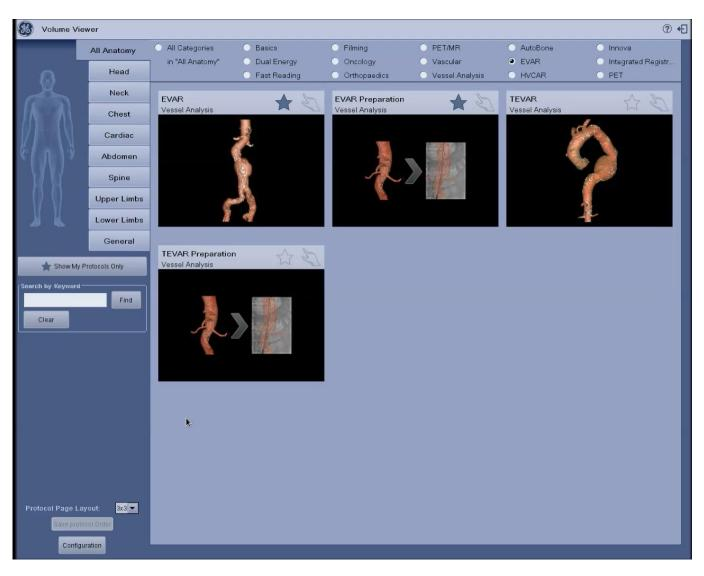

Planning

Fusion

#### **EVAR ASSIST... automatic vessels tracking**

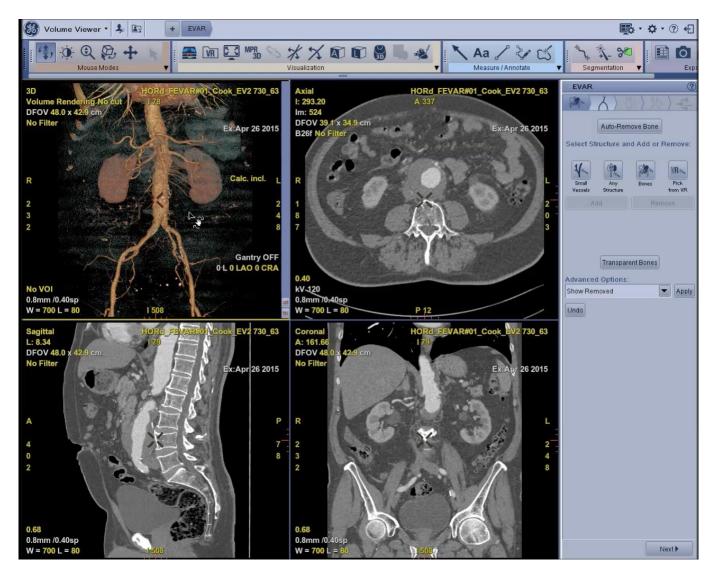

Planning

#### **EVAR ASSIST ... smooth centerline edition**

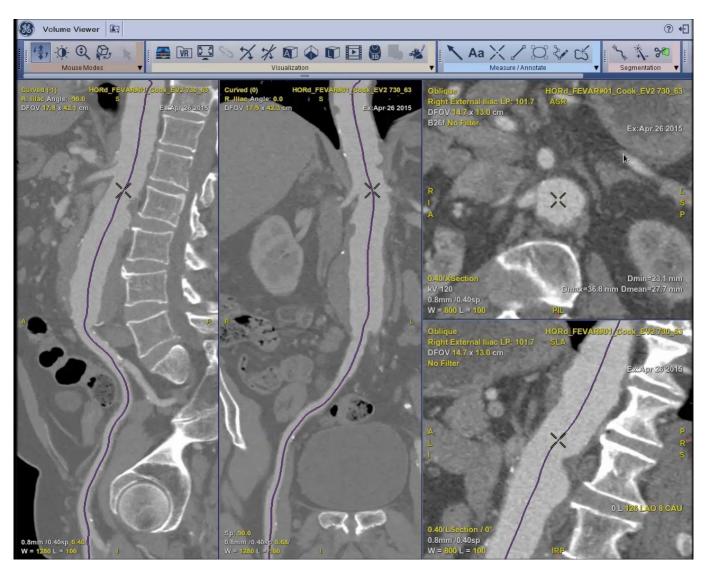

Planning

Fusion

# EVAR ASSIST ... automatic ostia detection & key measurements

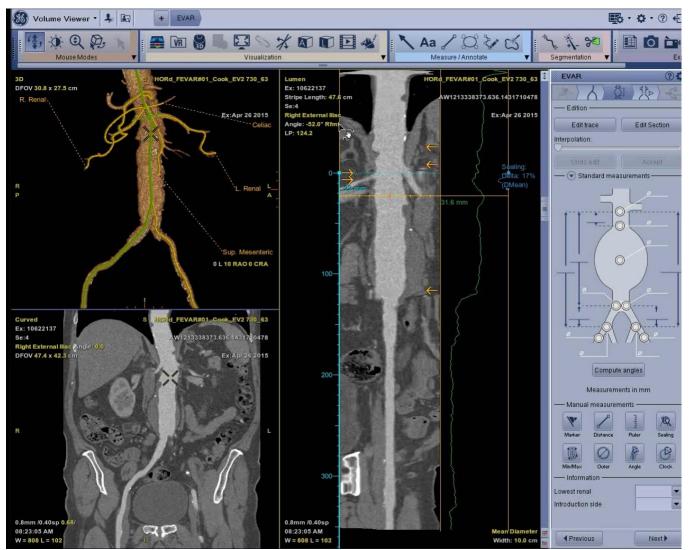

#### Planning

**Fusion** 

#### **EVAR ASSIST ... automatic clock positions**

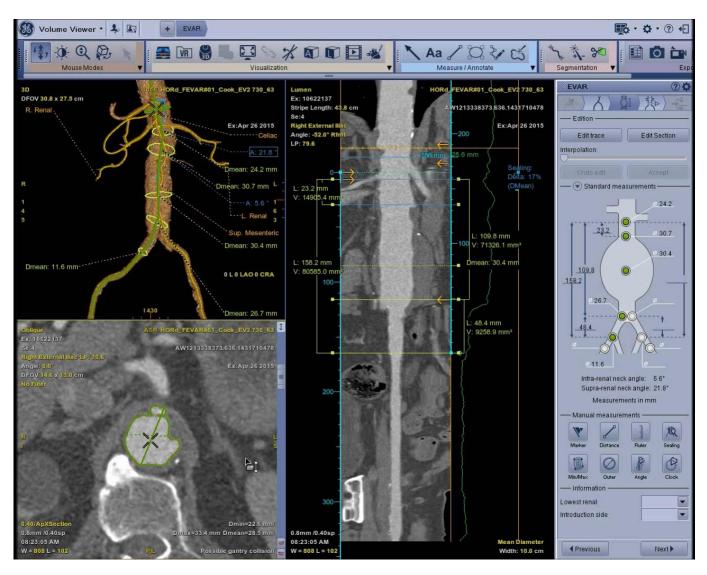

Planning

Fusion

#### **EVAR ASSIST ... automatic report generation**

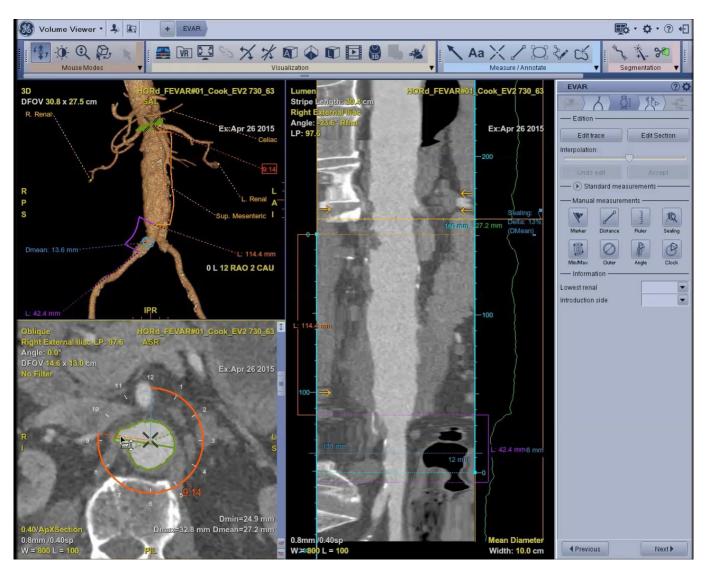

Planning

Fusion

### **EVAR ASSIST ... automatic fusion preparation 3D models and optimal angulations**

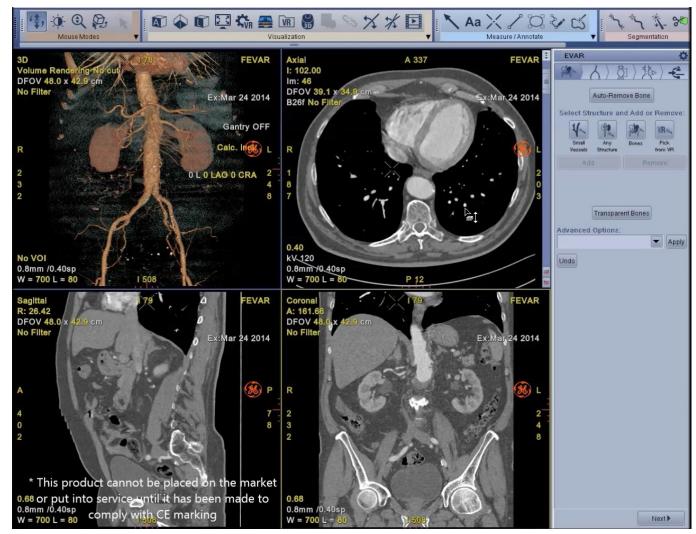

Planning

**Fusion** 

### **EVAR ASSIST ... automatic fusion preparation 3D models and optimal angulations**



Planning

**Fusion** 

#### Planning automatically exported to the C-arm

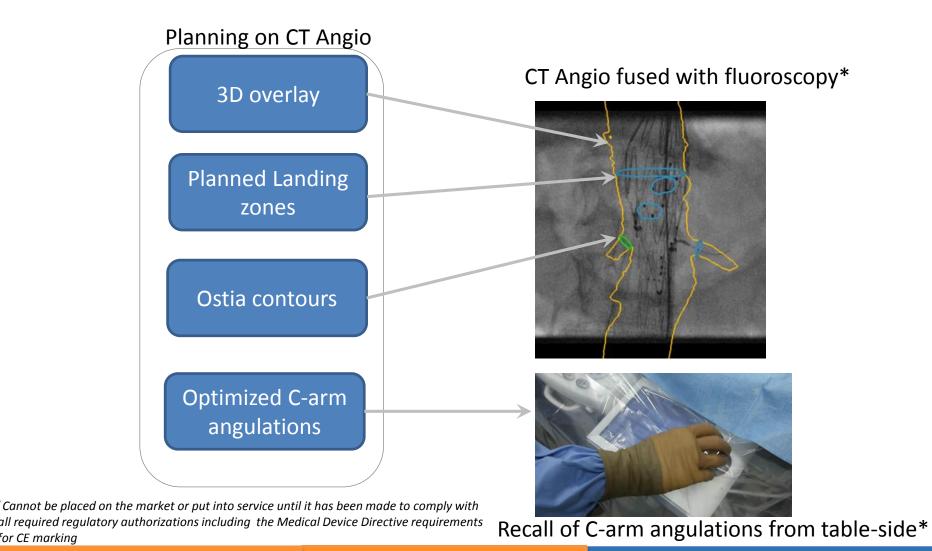

for CE marking

Planning

Fusion

#### Easy bi-view registration for 2D-3D fusion

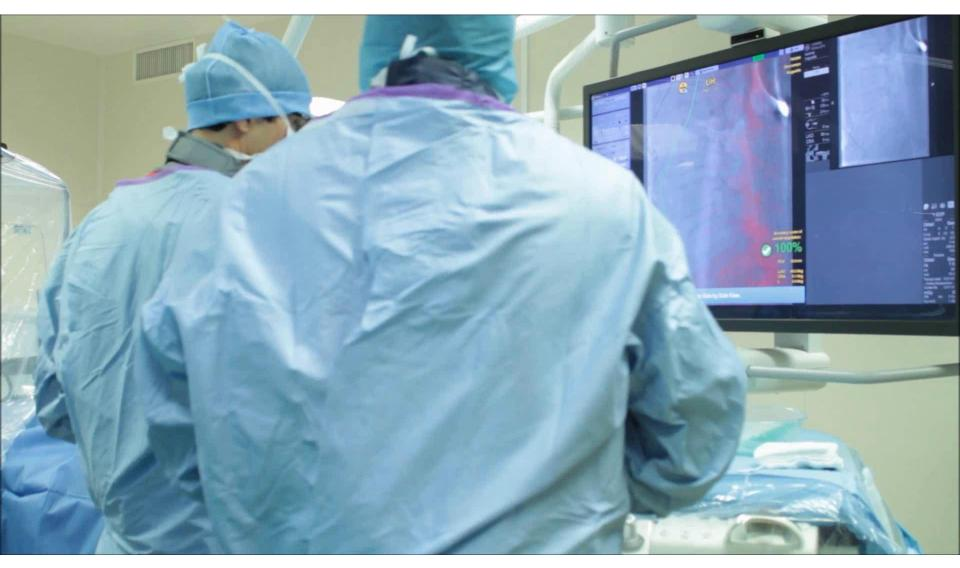

#### **Register pre Op CT from Table Side**

#### **Reposition anatomy without fluoro**

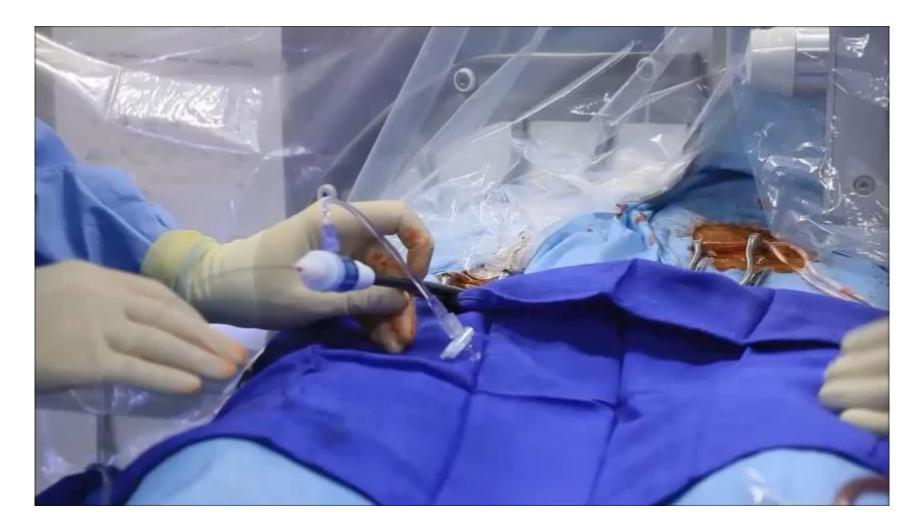

Planning

Fusion

#### Evaluation of Visceral Artery Displacement by Endograft Delivery System Insertion

Blandine Maurel, MD, PhD<sup>1</sup>; Adrien Hertault, MD<sup>1</sup>; Teresa Martin Gonzalez, MD<sup>1</sup>; Jonathan Sobocinski, MD, PhD<sup>1</sup>; Marielle Le Roux, MD<sup>1</sup>; Jessica Delaplace, MD<sup>1</sup>; Richard Azzaoui, MD<sup>1</sup>; Marco Midulla, MD, PhD<sup>2</sup>; and Stéphan Haulon, MD, PhD<sup>1</sup>

<sup>1</sup>Departments of Vascular Surgery and <sup>2</sup>Vascular Radiology, Hôpital Cardiologique, CHRU Lille, France.

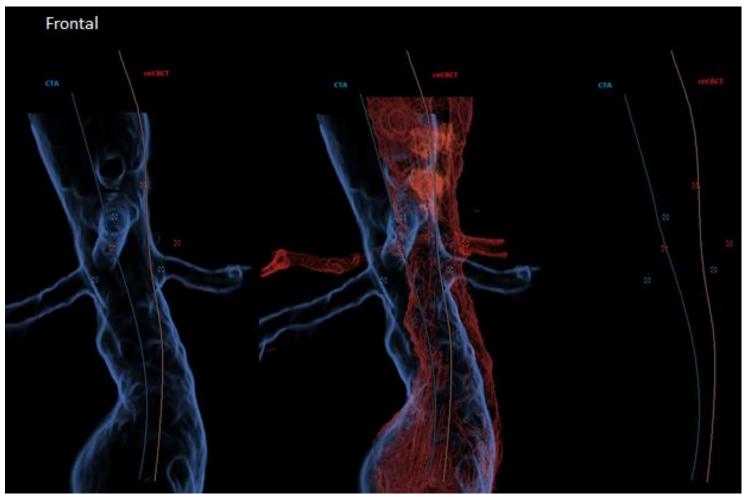

### **Endograft opening**

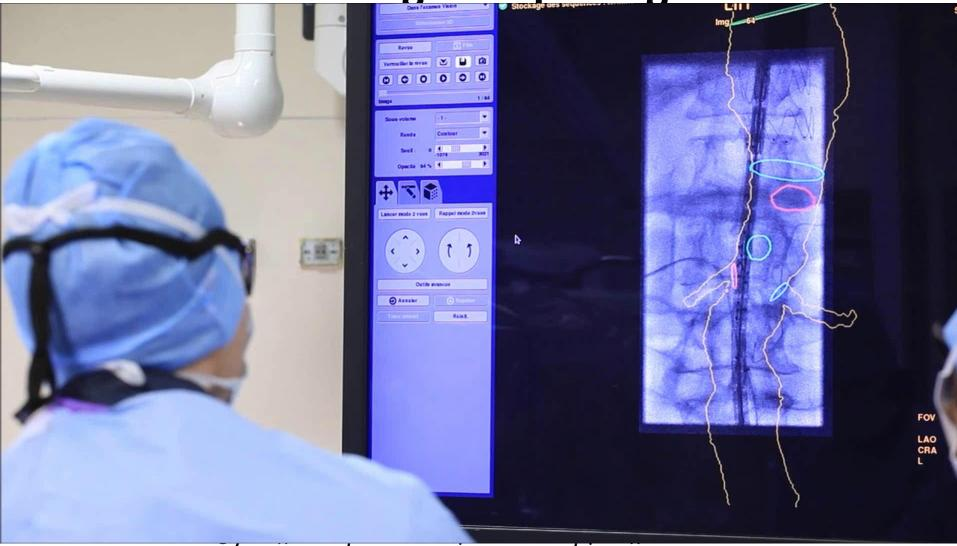

Planning

Fusion

## Endograft opening

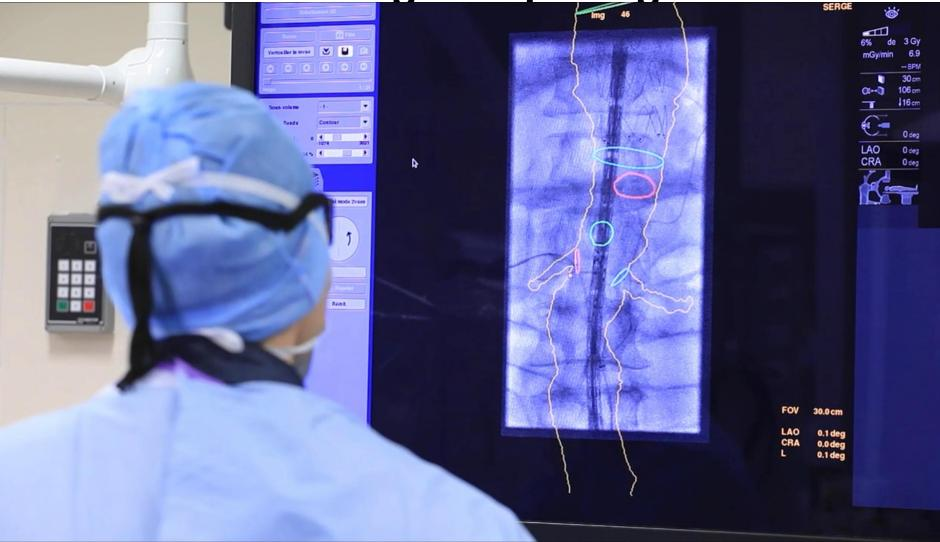

Planning

Fusion

#### **SMA** canulation

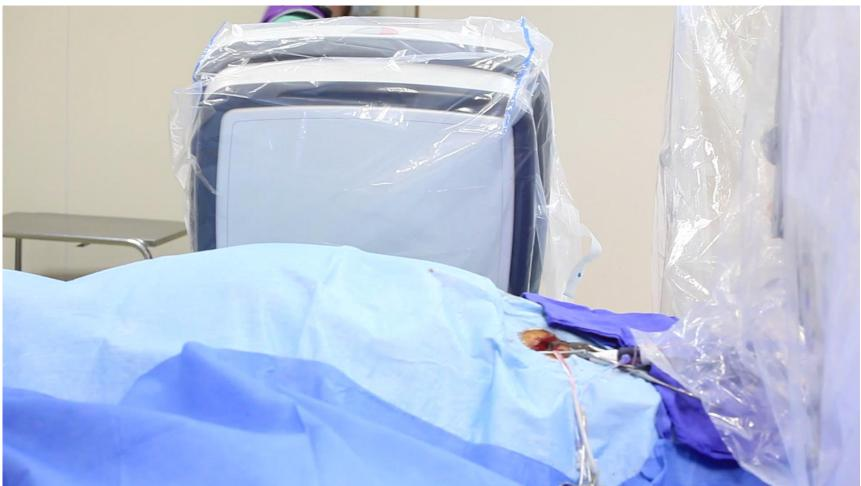

Automatic Reposition of table and gantry without fluoroscopy using preset working view for SMA

Planning	Fusion	Assessment

### **Bridging stent deployment**

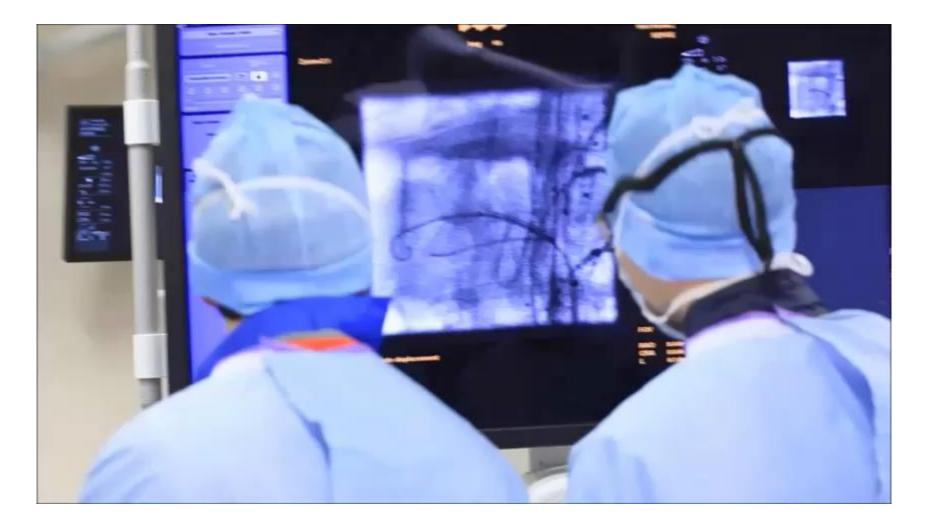

Planning

Fusion

#### **Iliac bifurcated components**

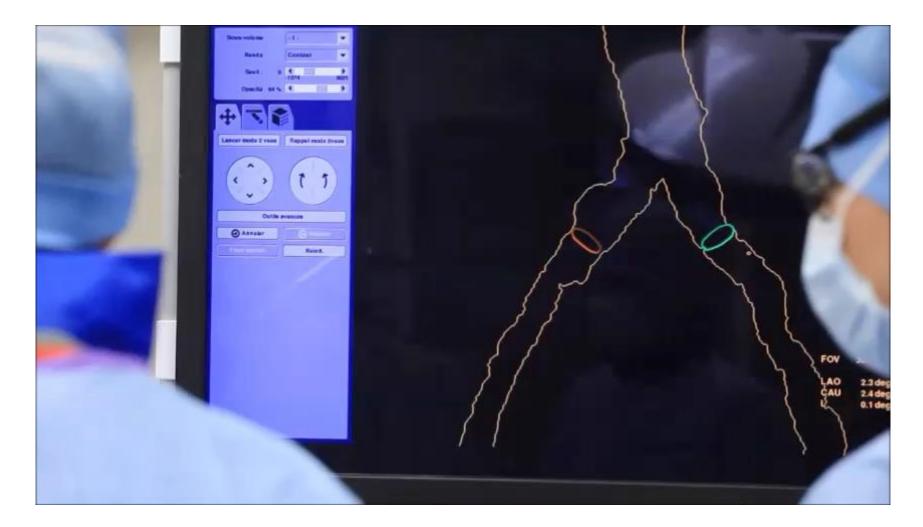

Planning

Fusion

#### **Completion CBCT assessment**

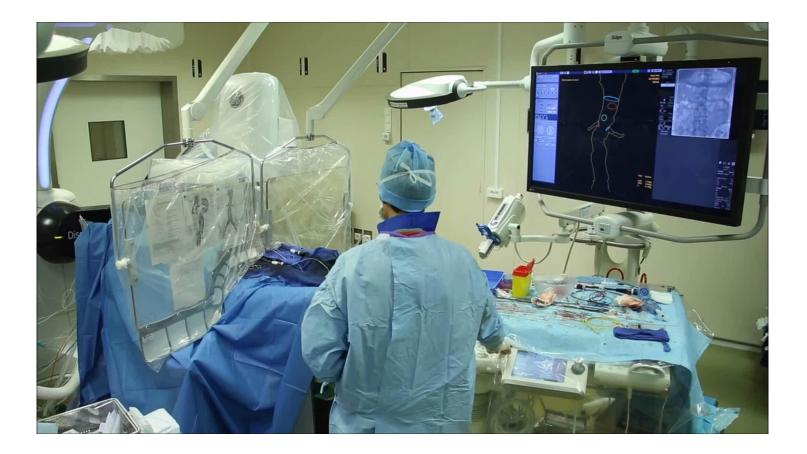

Easy acquisition with wide-bore C-arm of Discovery IGS 730

Planning

Fusion

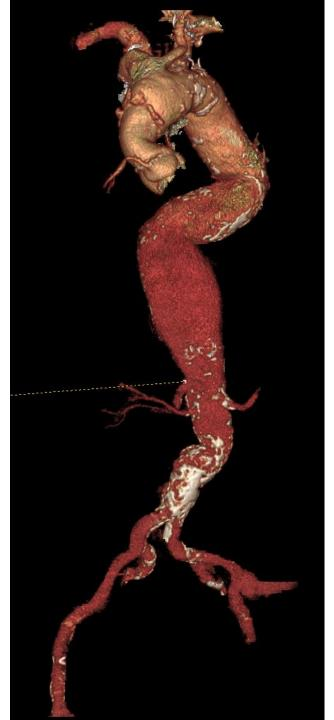

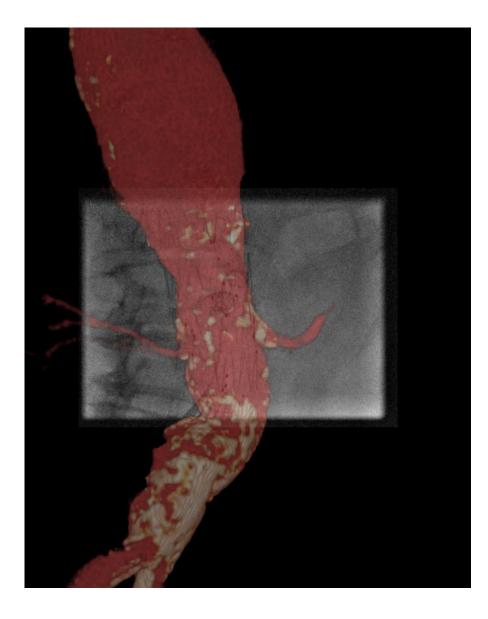

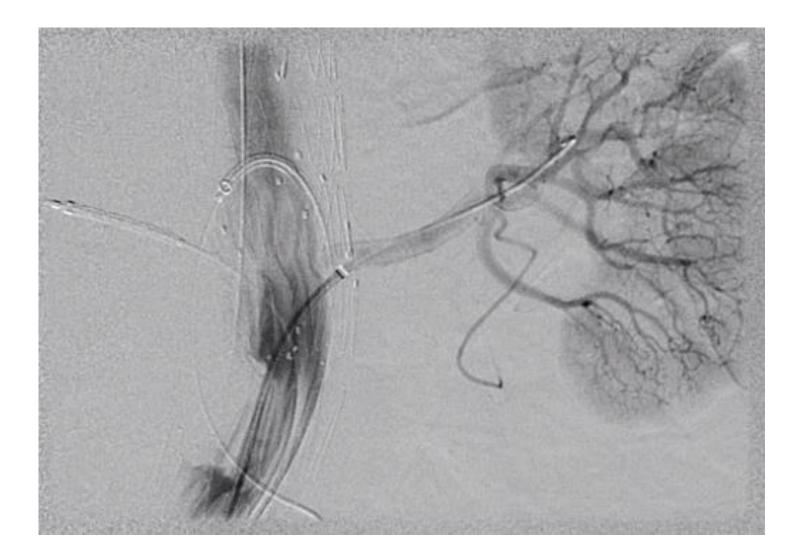

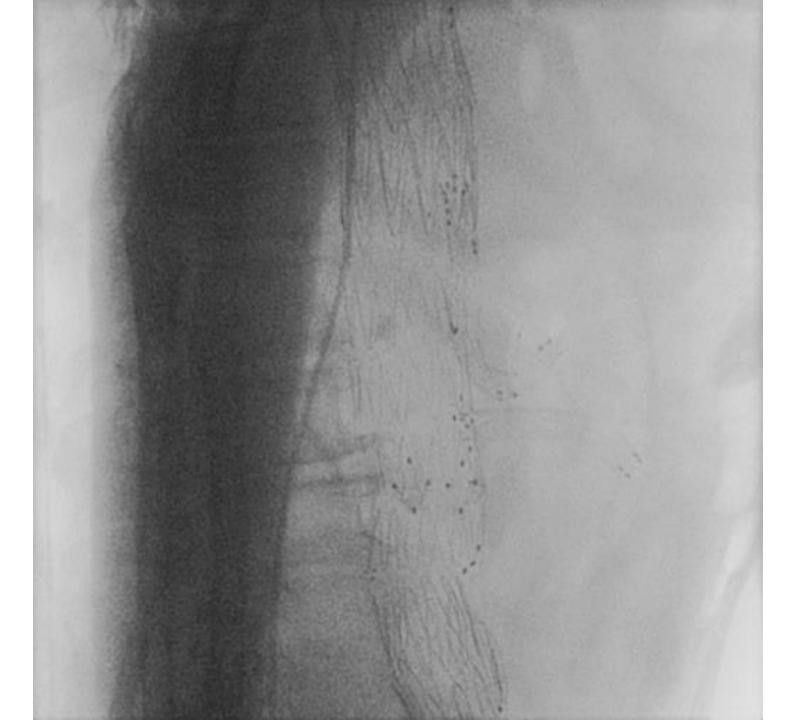

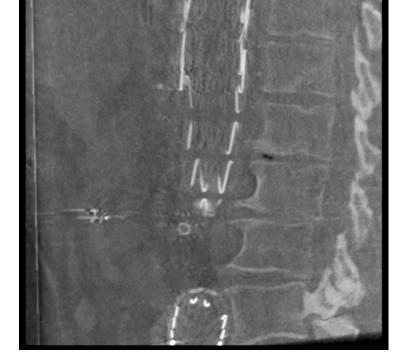

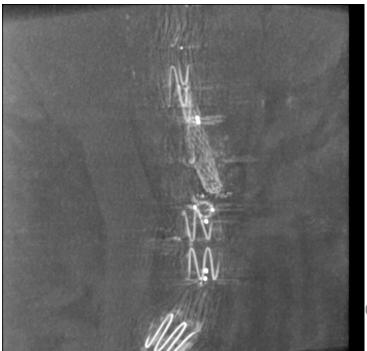

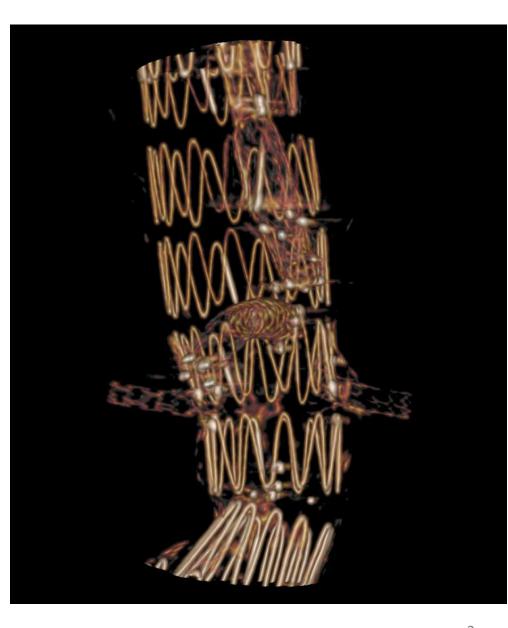

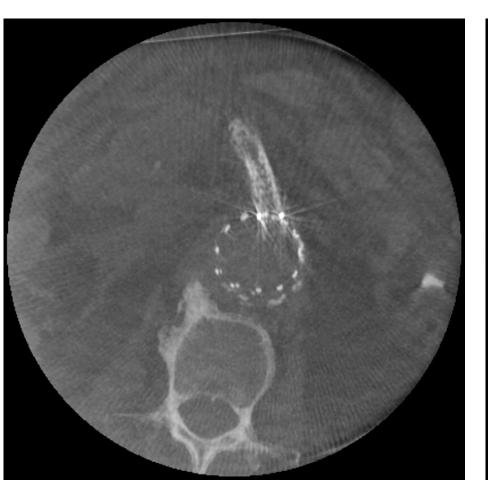

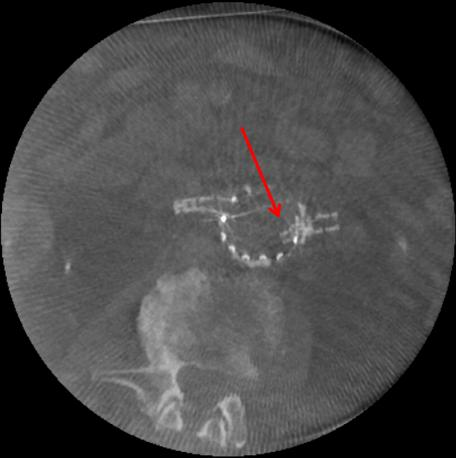

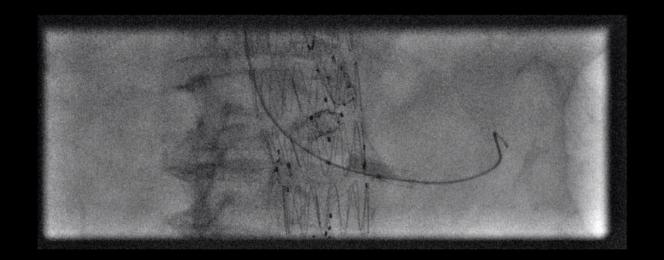

# Significant reduction in overall dose and contrast

Contrast and dose to patients during their hospital stay

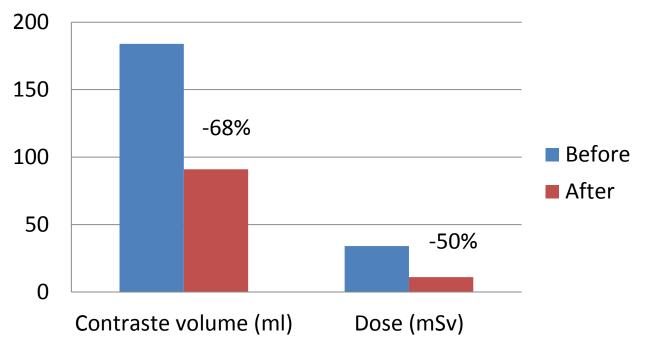

Planning	Fusion	Assessment

## Conclusion

- More than 700 cases performed using 2D/3D Fusion since 2012
- Ease of use and accuracy of sizing and fusion are crucial for routine use
- Integrated workflow of new EVAR ASSIST optimizes the use of pre-op data
- Leveraging 3D capabilities from sizing to fusion to assessment with Cone beam CT help to reduce dose and contrast throughout patients' hospital stay