Male – 64 years

- Kidney carcinoma treated by surgery and chemotherapy
- Bleeding in the posterior fossa in April 2010
- Imaging (not seen): no intracranial metastasis
- Next diagnostic step: DSA

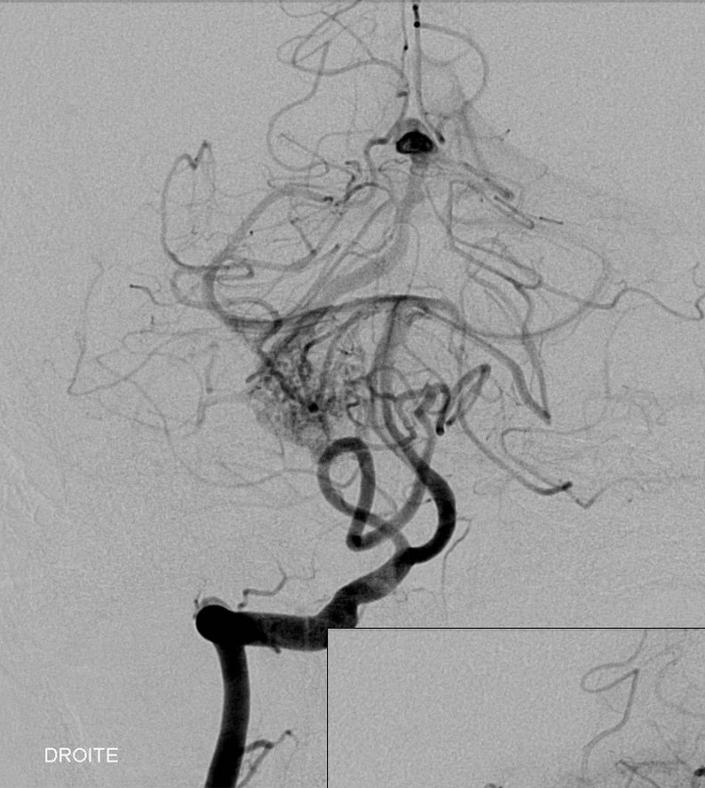

DROITE



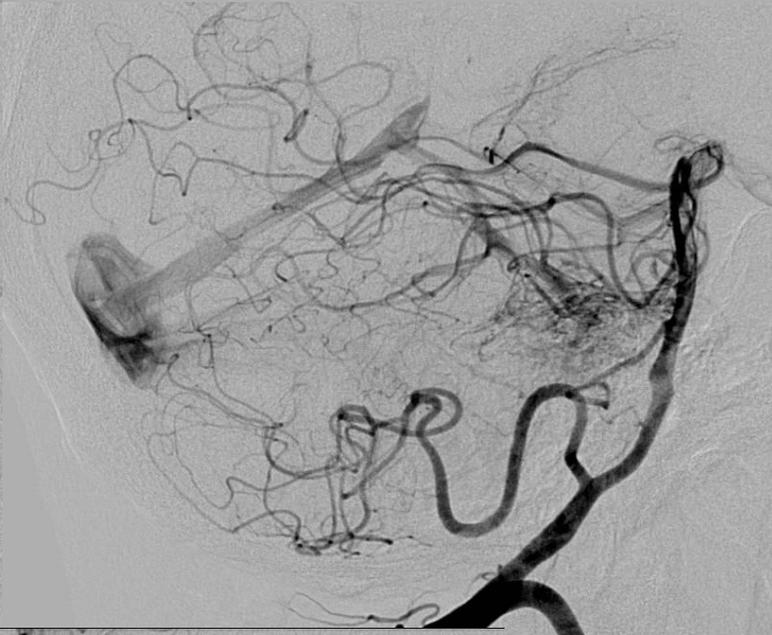

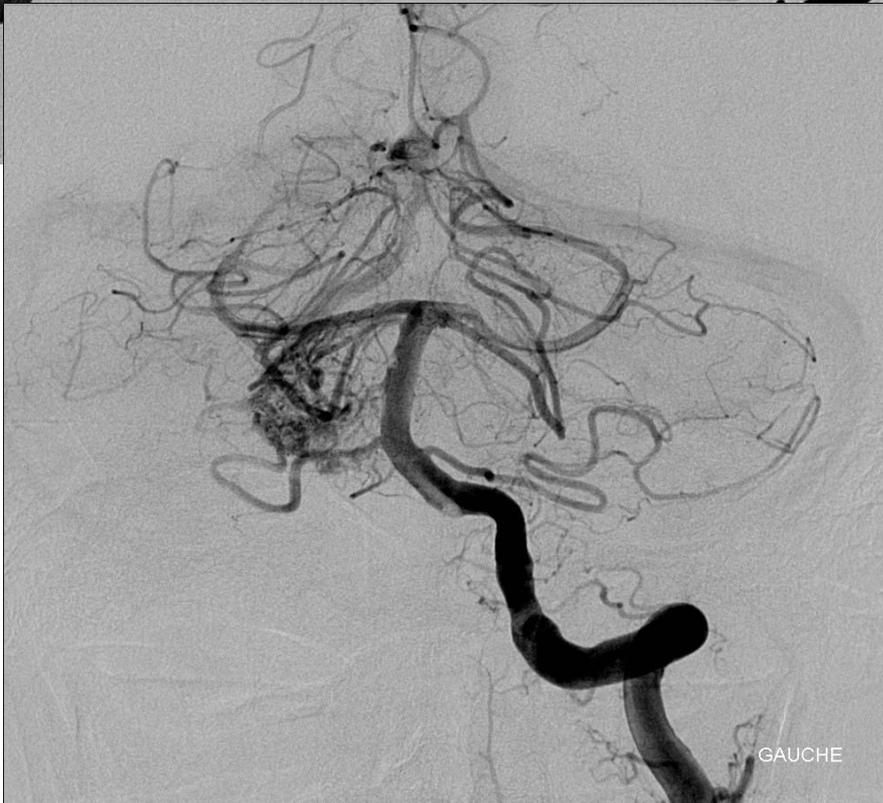

GAUCHE



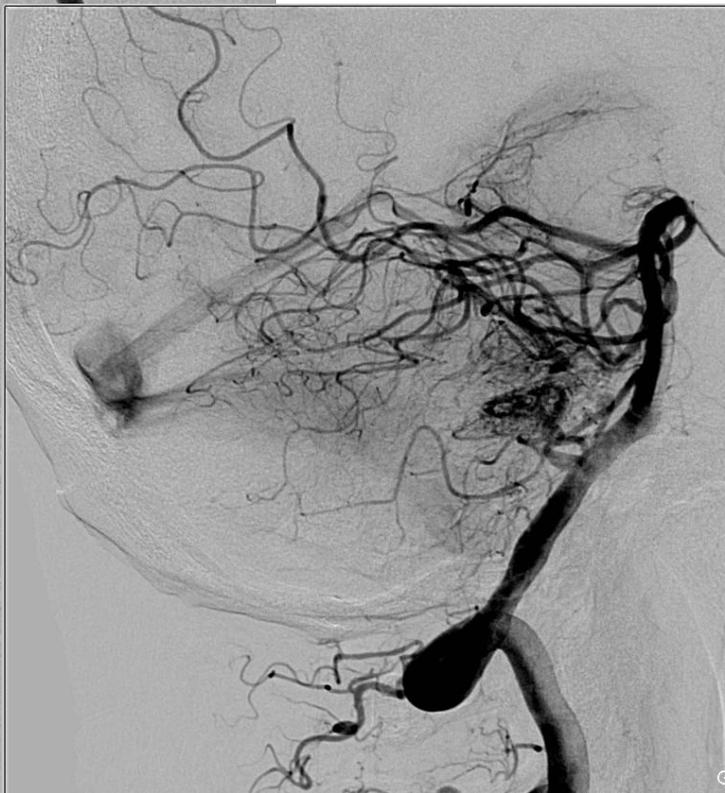

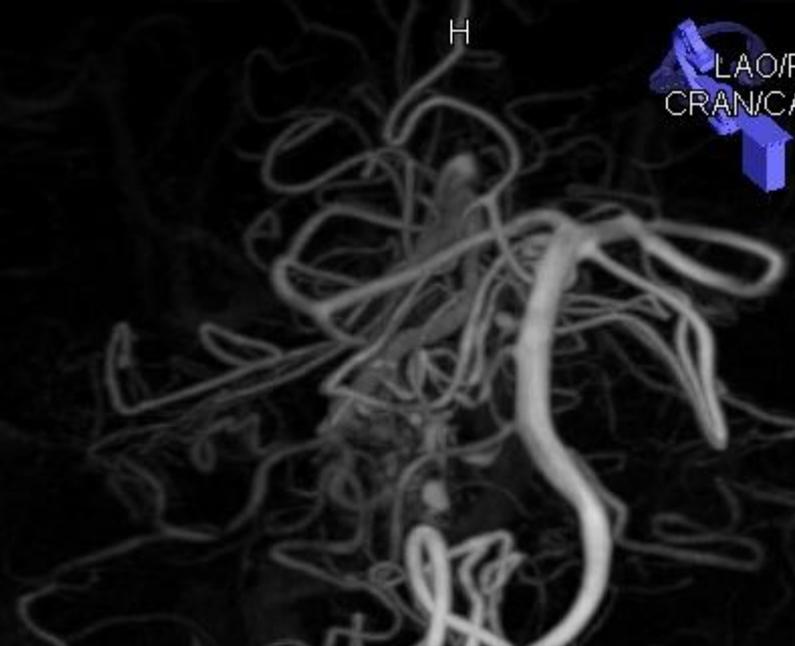

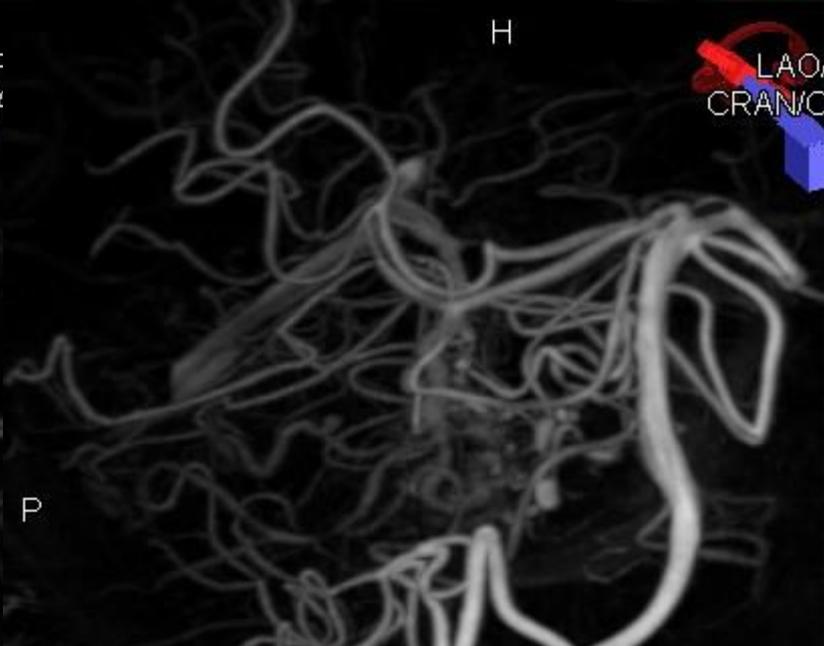

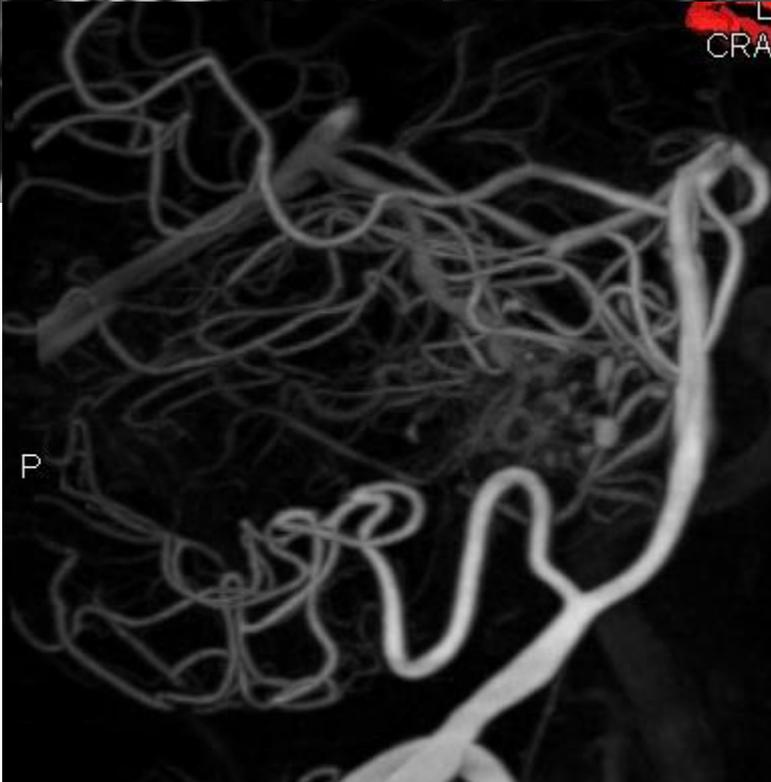

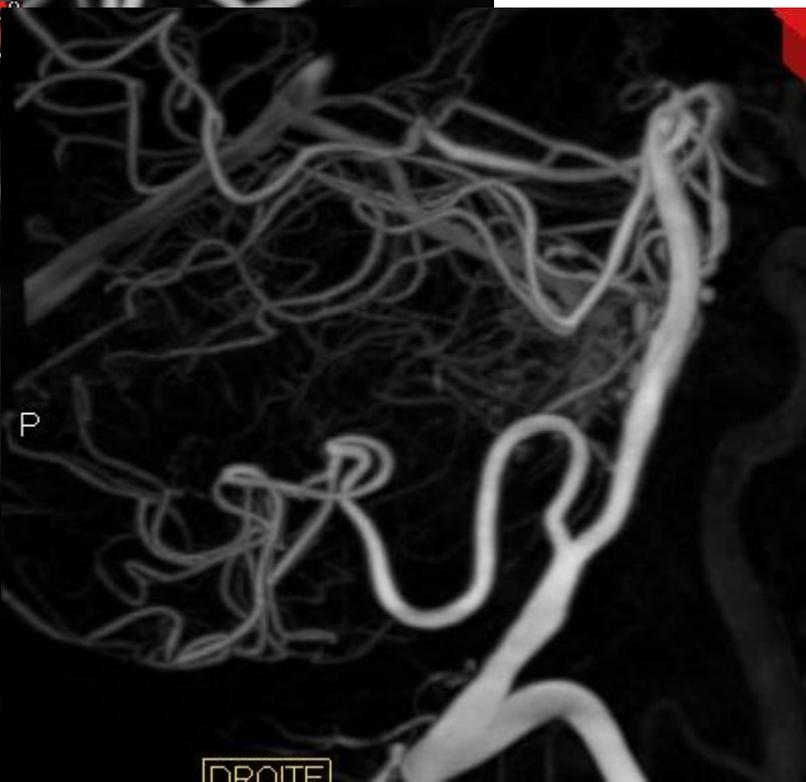

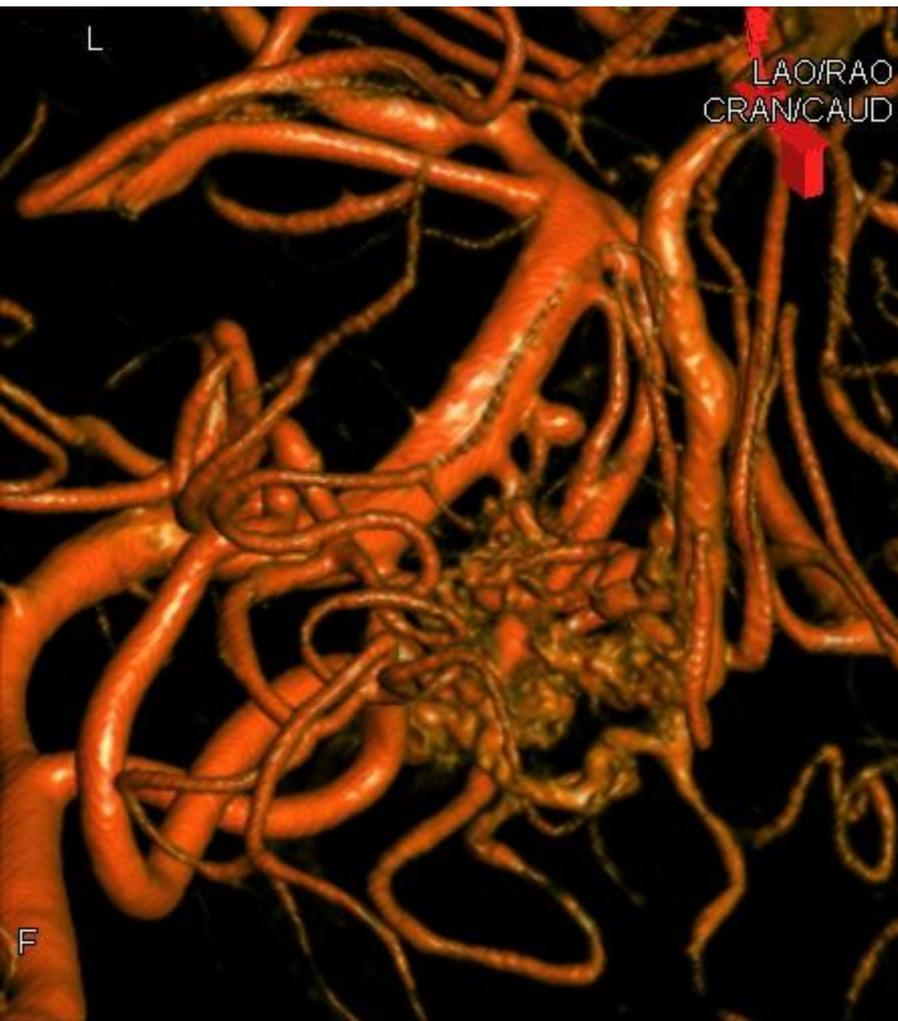

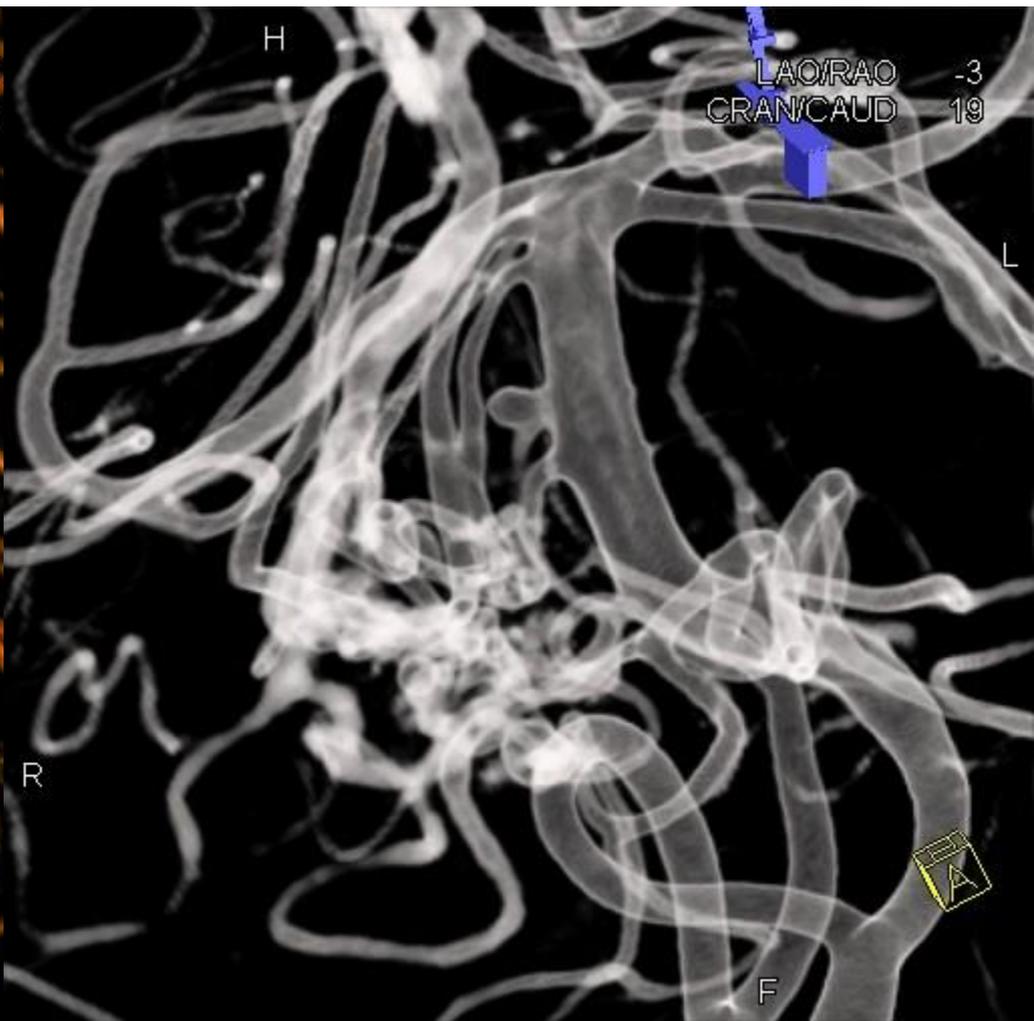

Treatment strategy?

- Nothing?
- Treatment of the aneurysm?
- Treatment of the AVM?
 - Embolization:
 - Onyx?
 - Glue?
 - Surgery?
 - Radiosurgery?

1h after DSA: clinical deterioration



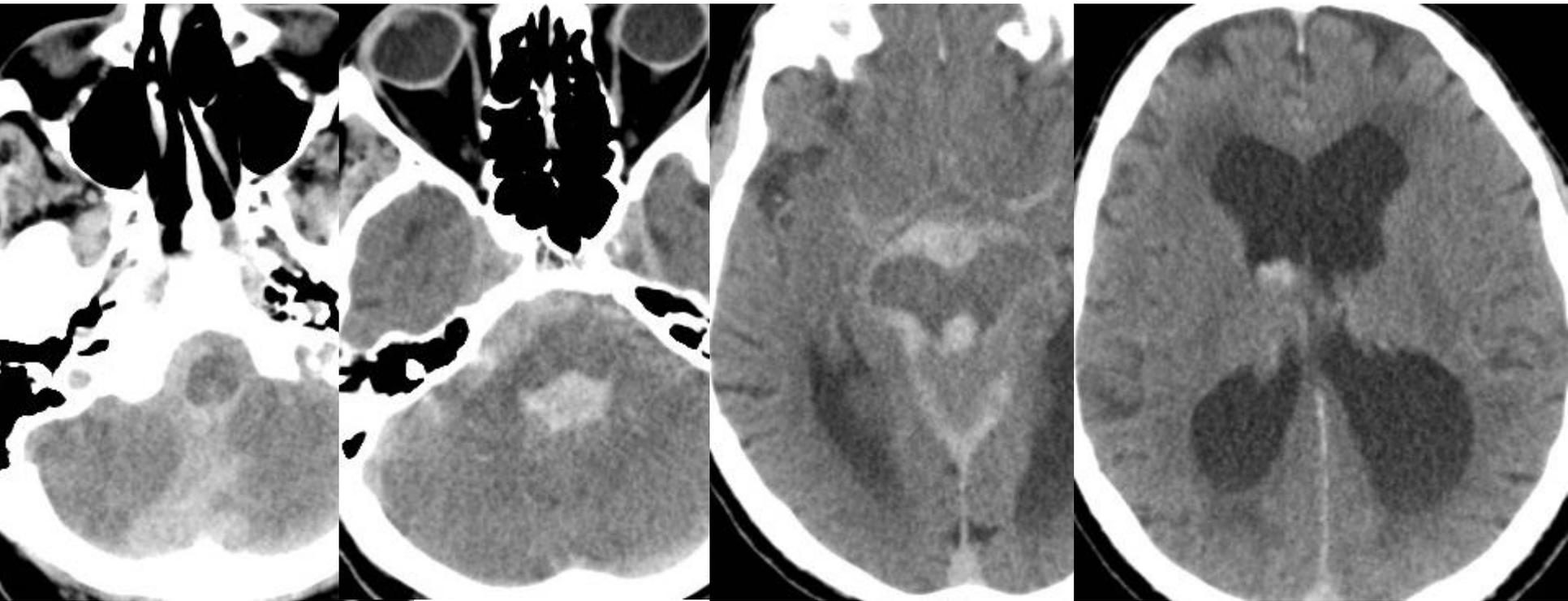

6h later



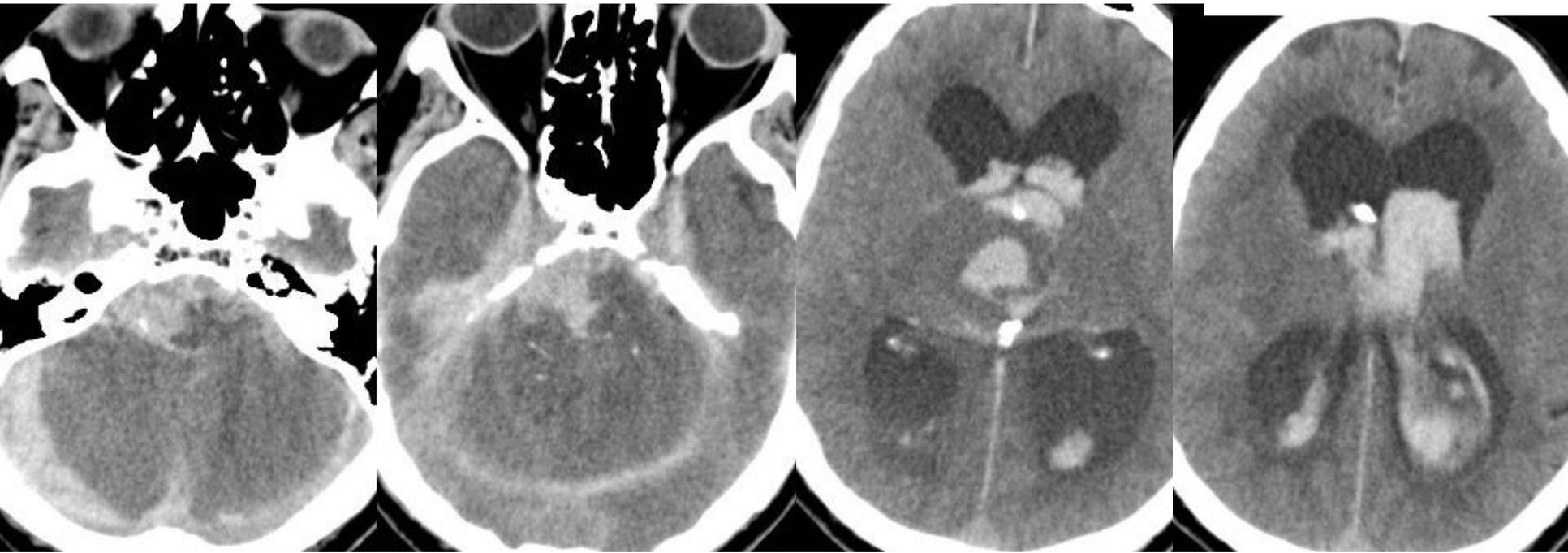

Questions

- Mechanism?
 - Rupture of aneurysm?
 - Rupture of AVM?
- Management?