



i-MEET

NEXT GENERATION

Multidisciplinary European Endovascular Therapy

Practical approach to BTK disease

L. Maene

Disclosure of Interest

Speaker name:L. Maene.....

☐ I have the following potential conflicts of interest to report:

☐ Consulting

☐ Employment in industry

☐ Shareholder in a healthcare company

☐ Owner of a healthcare company

☐ Other(s)



I do not have any potential conflict of interest

Practical approach to BTK disease

Session 01

PTA & Drugs

Session 02

Scaffolding & Drugs

Session 03

Angiosomes

Short lesions





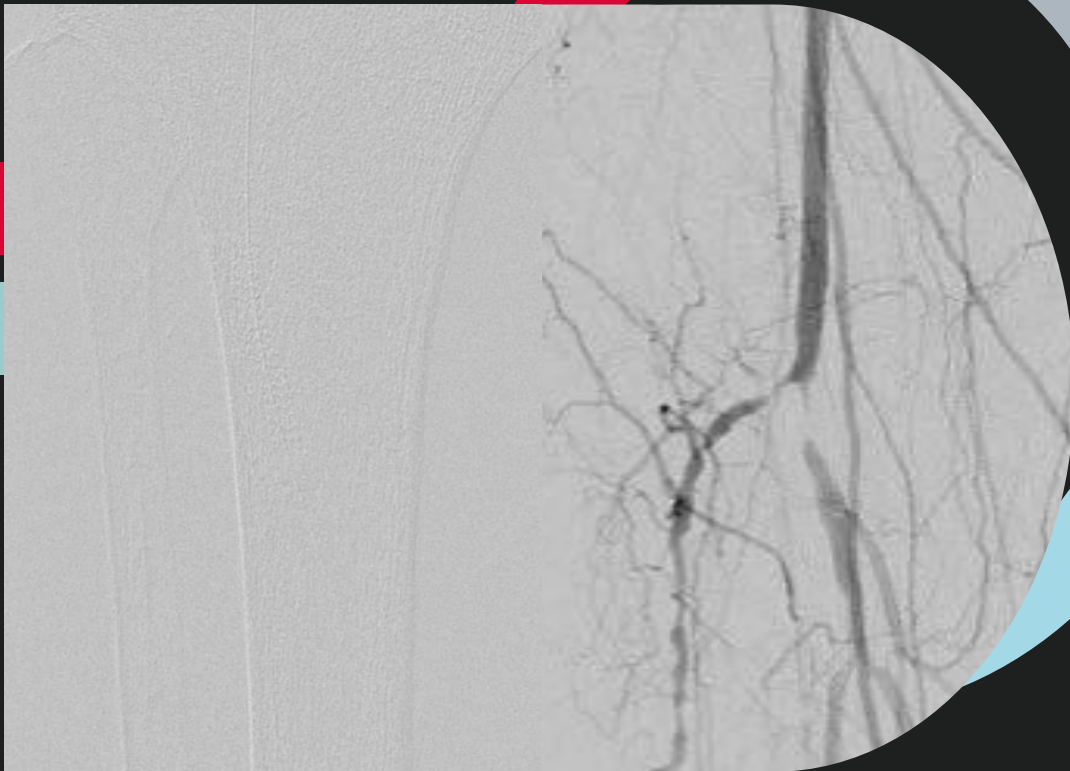

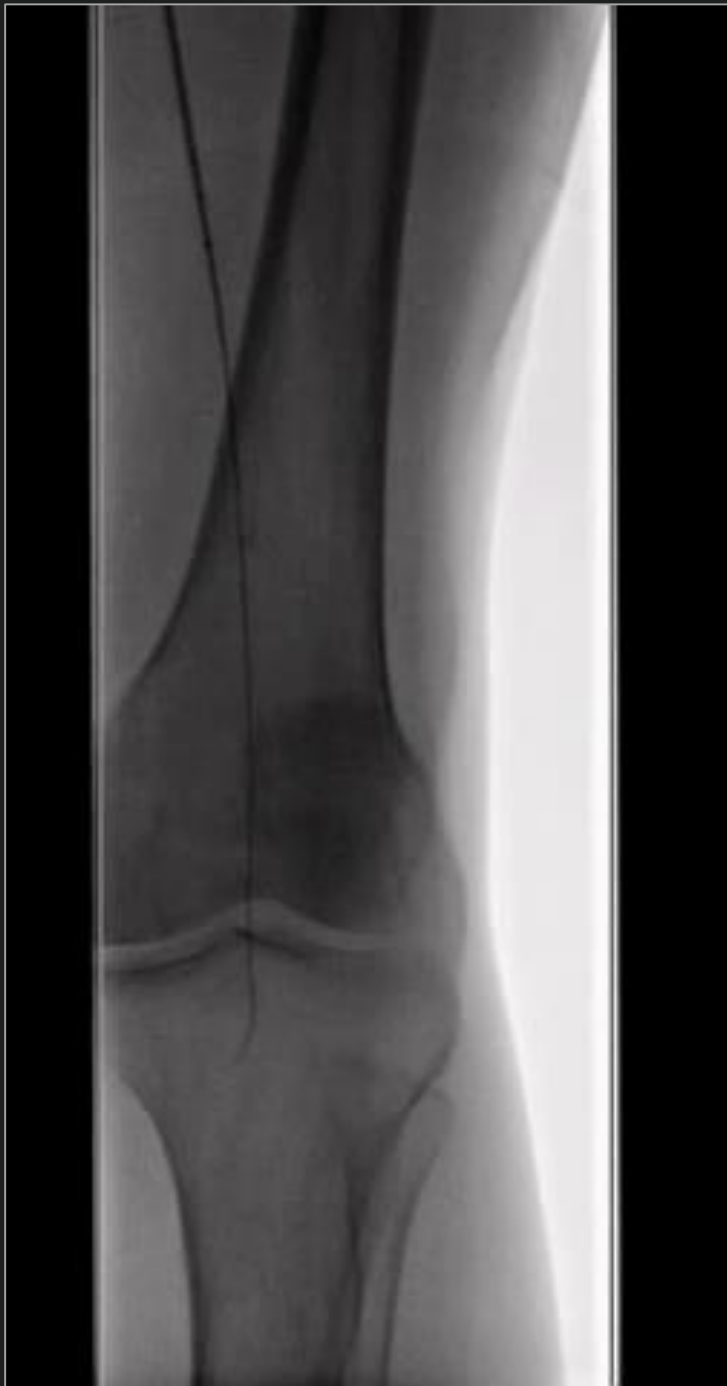

- 64 Y Patient
- Multiple ulcers left foot
- Antegrade Left CFA
- 45 cm 5Fr Sheath
Destination Terumo
- 0.014 Command ES
Abbott Vasc



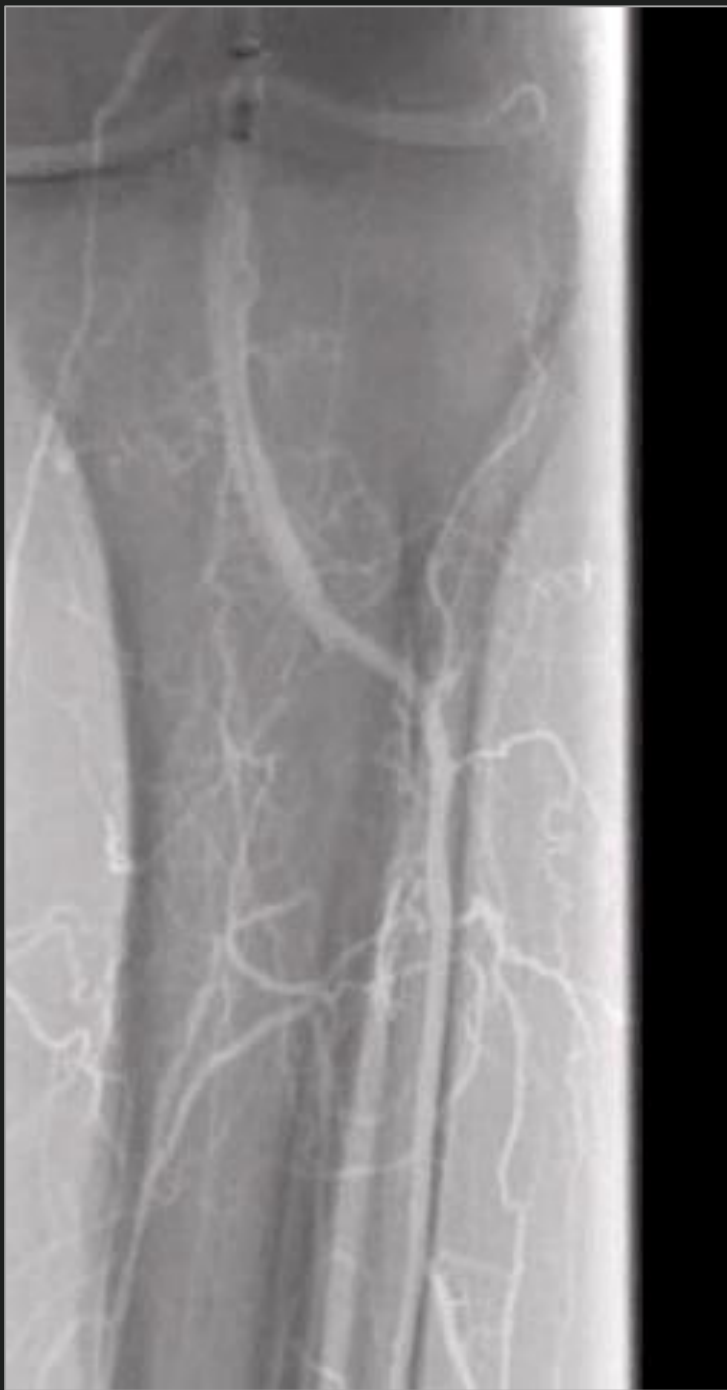

- Gentle probing
- Drilling – Rapid spin
- 0.014 Command ES

Abbott Vasc



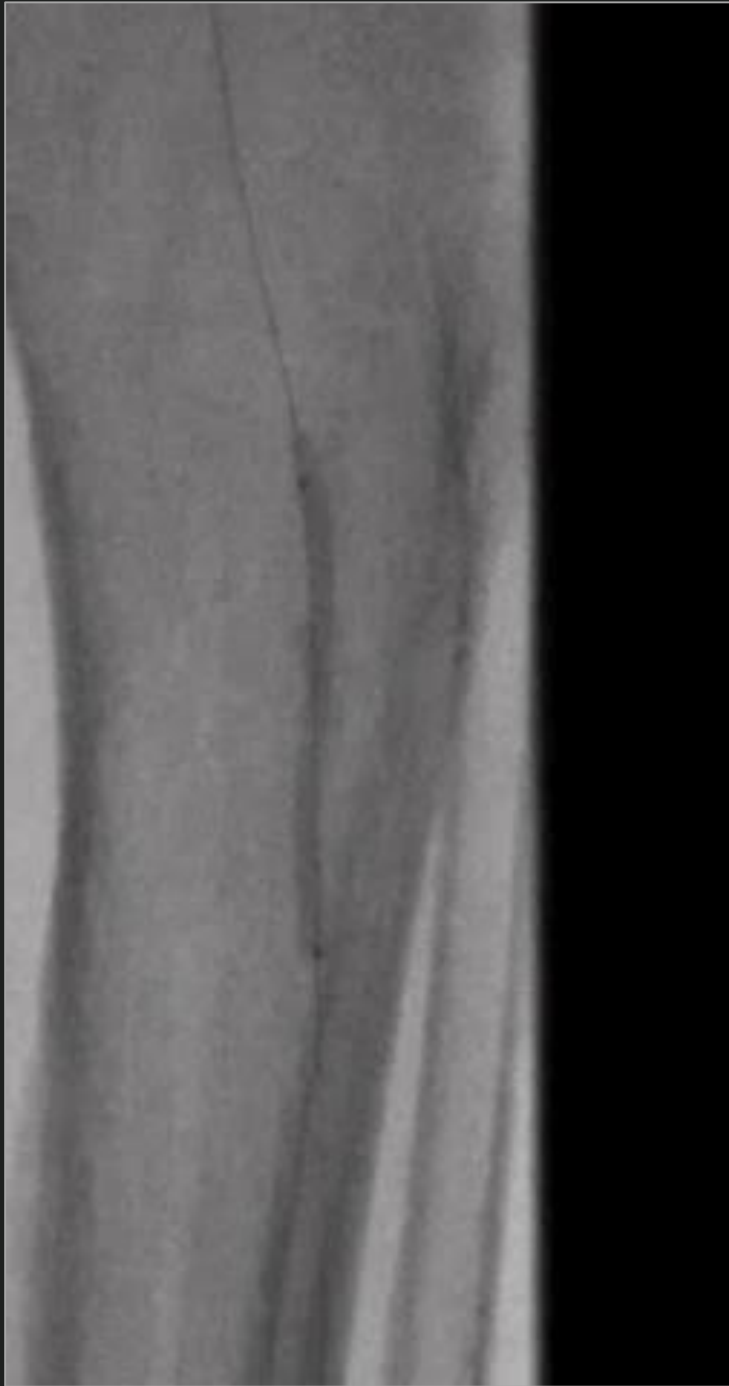

- Search for the Posterior Tibial Artery
- Predilatation of Tibio-Peroneal Trunc

Passeo 14 (3 – 40)

Biotronik

Ca++ Bifurcation

- Safety wire (Peroneal)

0.014 Command ES

Abbott Vasc

- Predilatation of Posterior Tibial Artery (ostium)

Passeo 14 (3 – 40)

Biotronik

Passeo 14 (2,5 – 40)

Biotronik





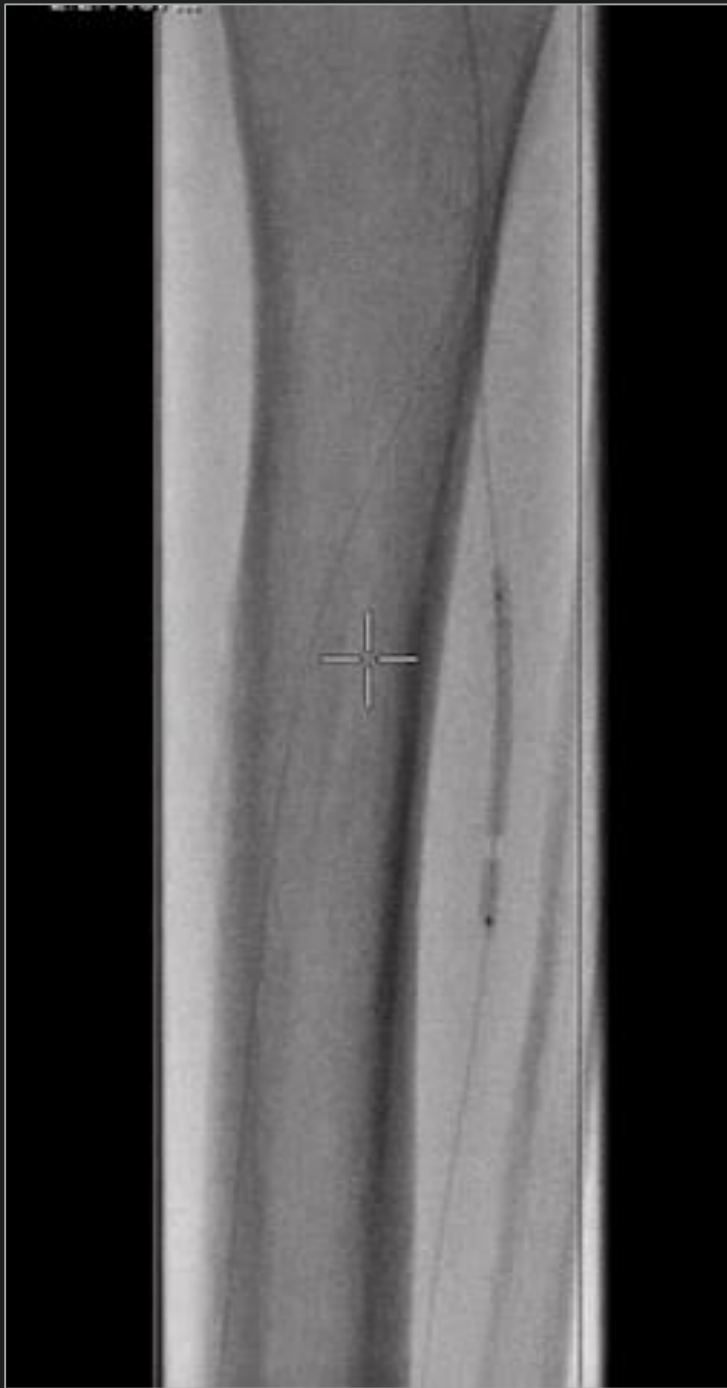

- Safety wire

0.014 Command ES

Abbott Vasc

- Dilatation of Peroneal Artery (ostium)

Passeo 14 (2,0 – 40)

Biotronik

- 45 cm 6Fr Sheath

Destination Terumo

- Kissing PTA

Passeo 14 (2,0 – 40)

Passeo 14 (2,5 – 80)

Biotronik



- Stenting into the main outflow, ...
- DES ?
- Xpert Pro 4 – 40

Abbott Vasc

- Kissing PTA

Passeo 14 (2,0 – 40)

Passeo 14 (2,5 – 80)

Biotronik





i-MEET

NEXT GENERATION

Multidisciplinary European Endovascular Therapy

