

CASE REPORTS

Male, 82 years old

Critical right limb ischemia

Previous Vascular Surgery

- **29/01/2016** : Stenting SFA + angioplasty of popliteal artery
- **08/02/2016** : angioplasty of popliteal artery
+ transmetatarsal amputation of the great toe
- **21/03/2016** : angioplasty of peroneal artery
- **31/03/2016** : angioplasty of popliteal artery

photo

- Clinical

Popliteal lesion



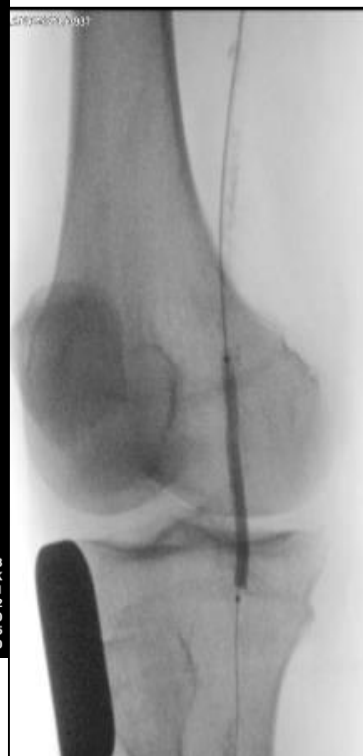

Below the knee status



Peroneal artery treatment

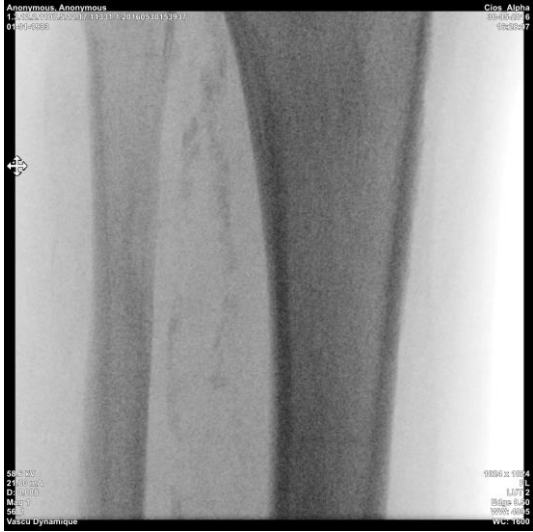

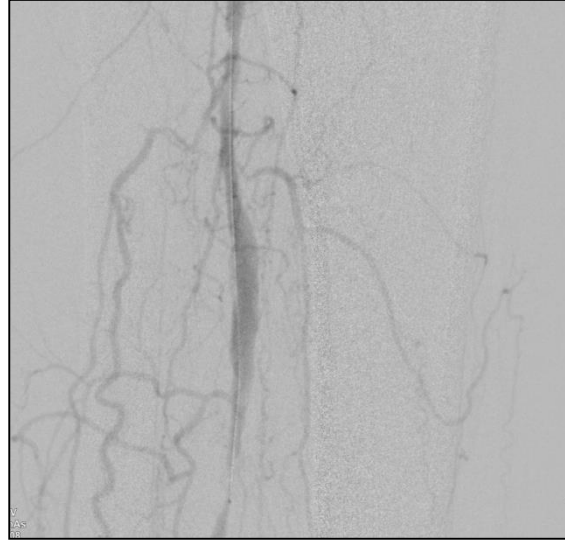

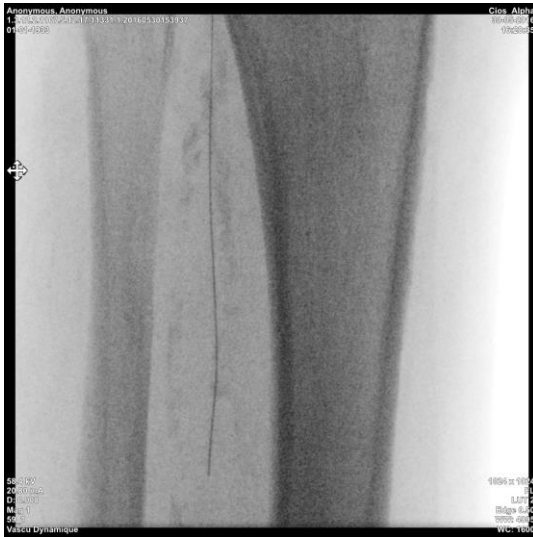

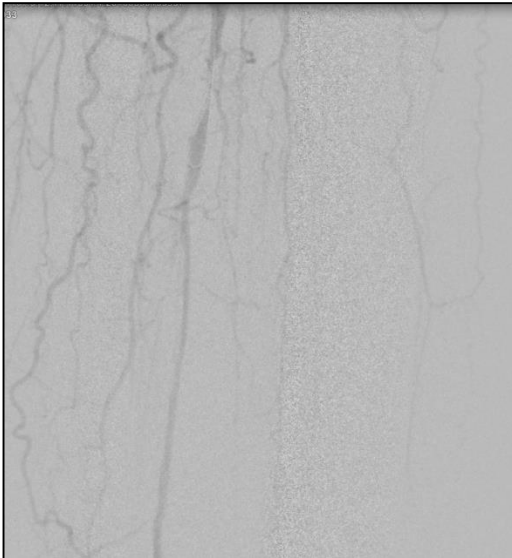

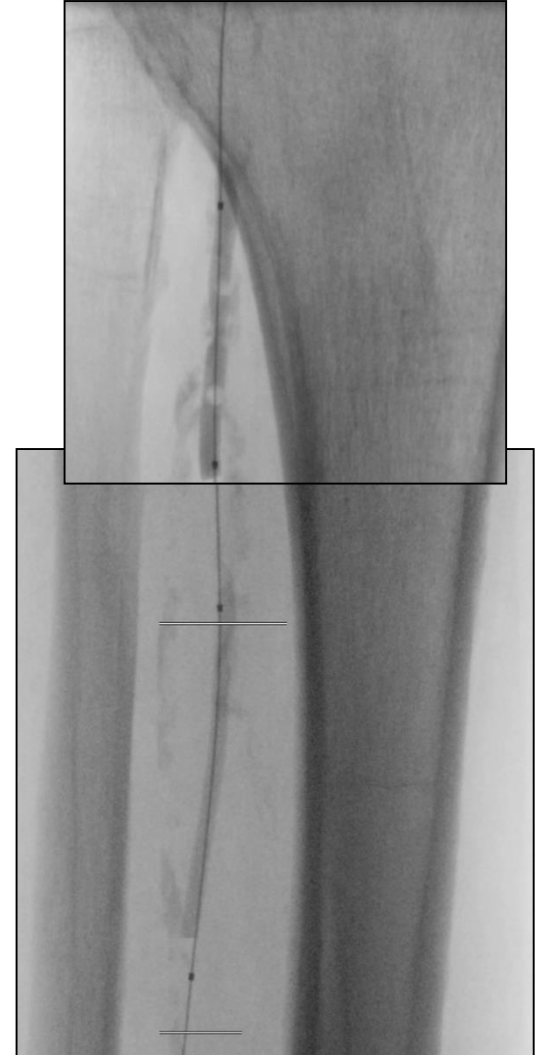

Result



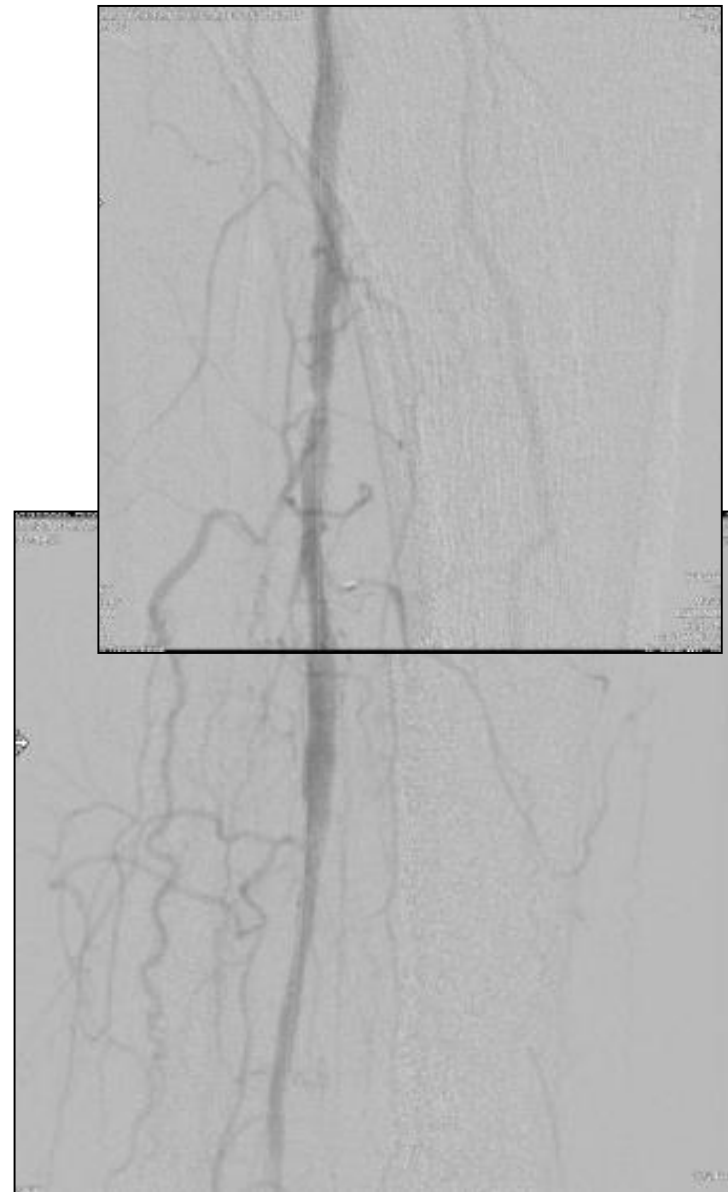

Focus treatment of posterior tibial artery

- Proximal lesion**



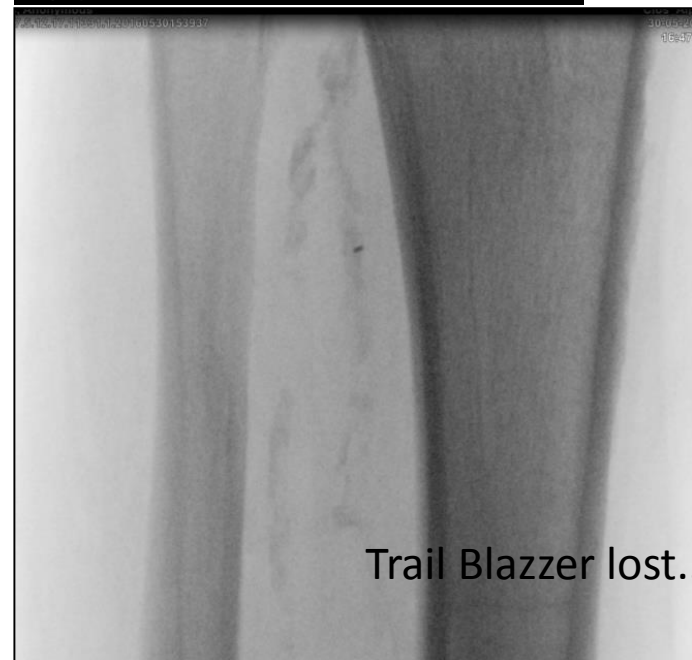

Trail Blazzer lost...

Focus treatment of posterior tibial artery

- Collateral way



Male, 82 years old
Critical right limb ischemia

Previous surgery of the contralateral limb :
angioplasty of anterior and posterior tibial
arteries

- HTA
- Dyslipidemia
- Past of smoking

Clinical status



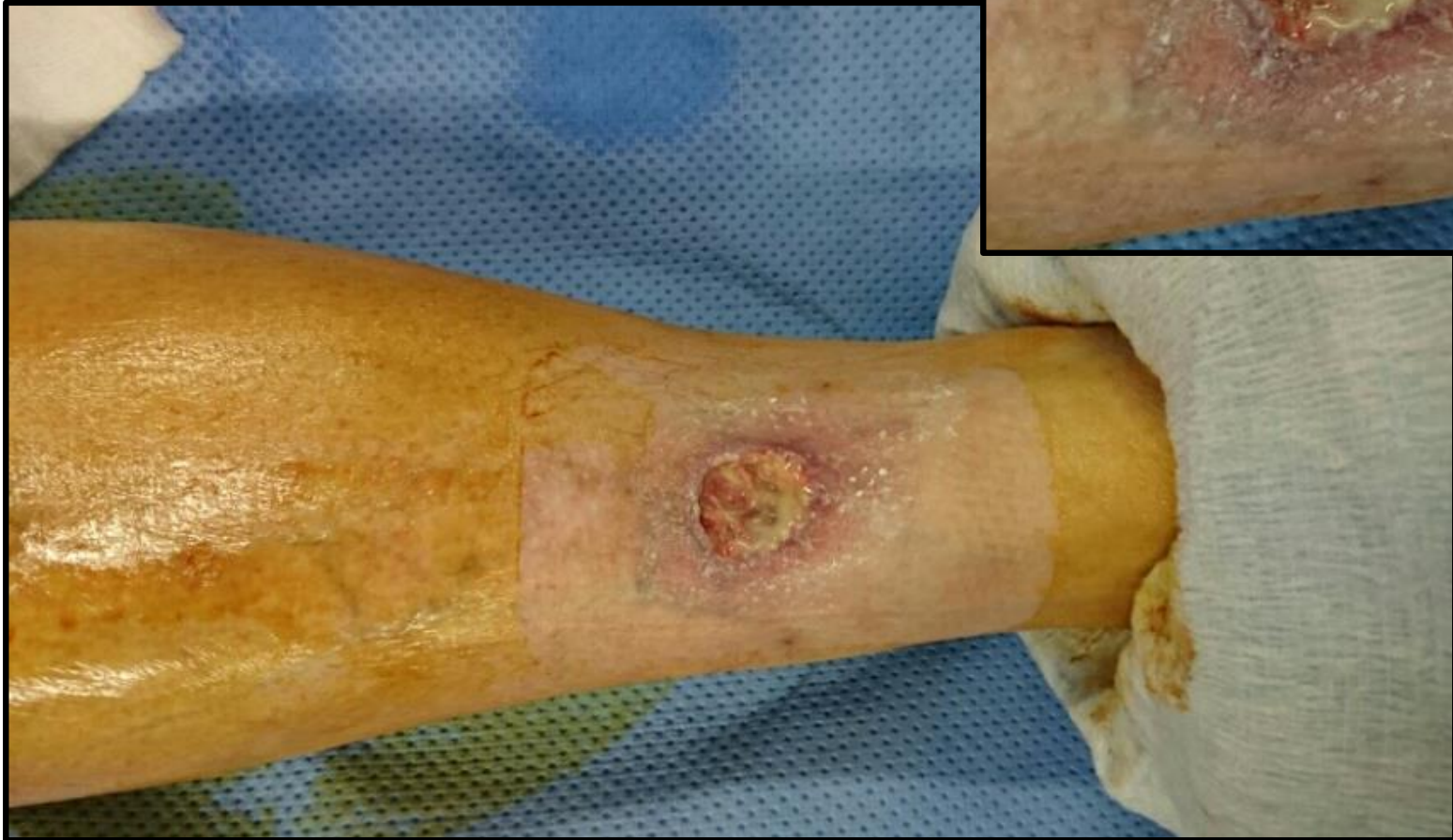

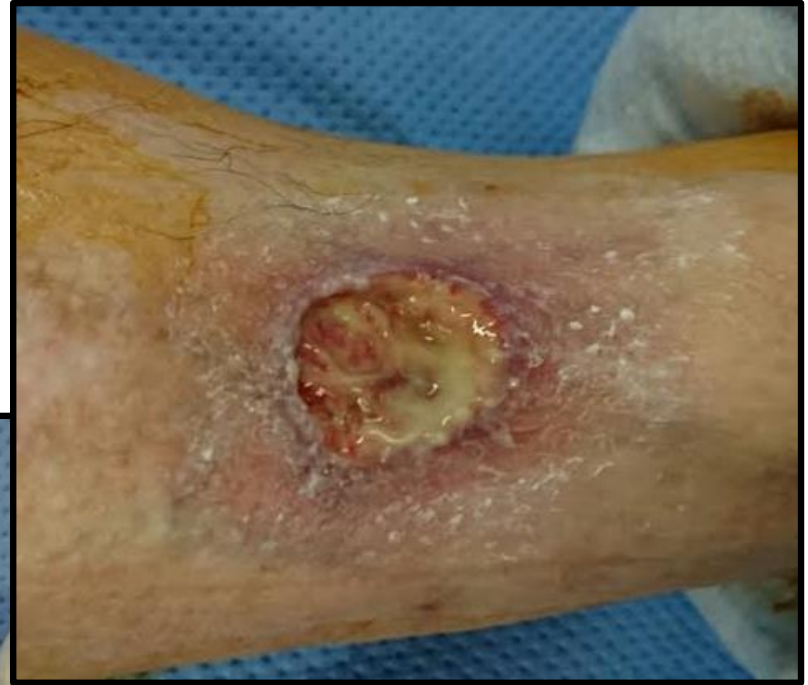

Below the knee status



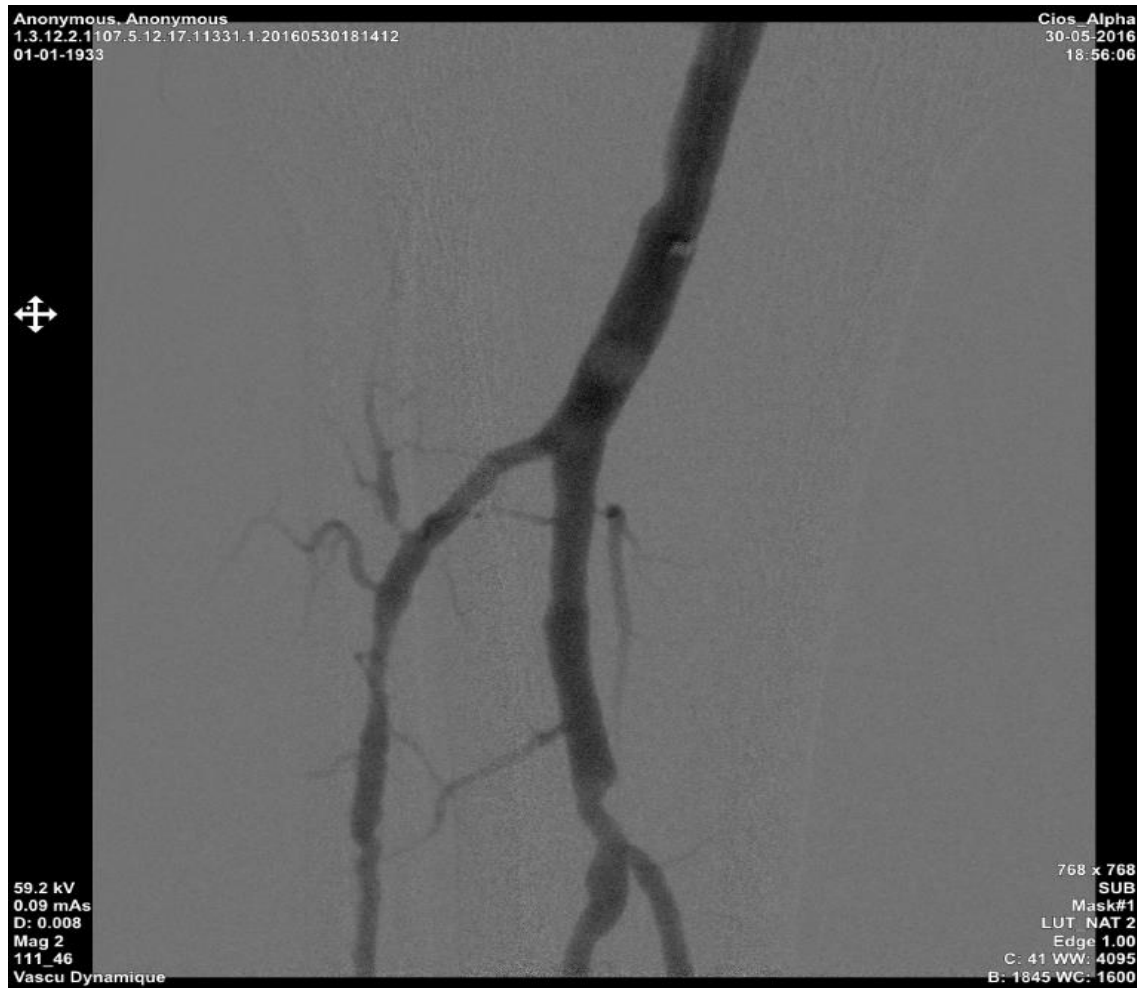

Anonymous, Anonymous
1.3.12.2.1107.5.12.17.11331.1.20160530181412
01-01-1933

Cios_Alpha
30-05-2016
18:26:45



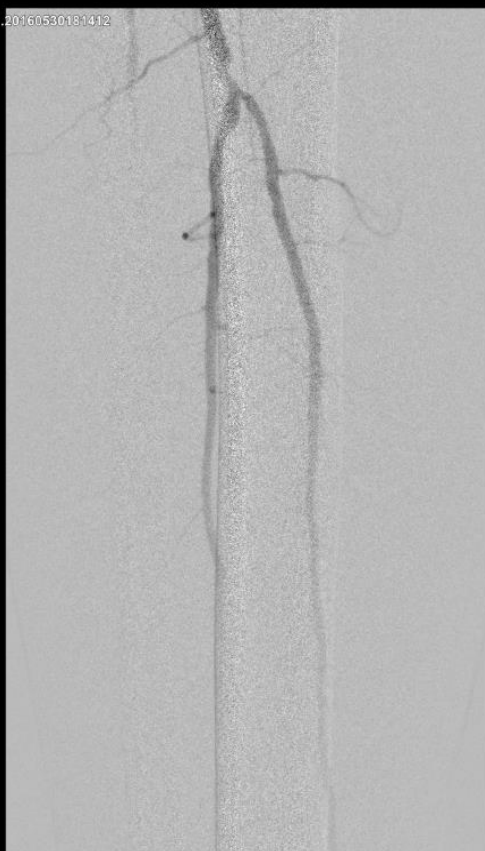

56.7 kV
0.06 mAs
D: 0.008
Mag 0
26_46
Vascu Dynamique

768 x 768
SUB
Mask#1
LUT_NAT 2
Edge 1.00
C: 86 WW: 4095
B: 3000 WC: 1600

Anonymous, Anonymous
1.3.12.2.1107.5.12.17.11331.1.20160530181412
01-01-1933

Cios_Alpha
30-05-2016
18:28:23

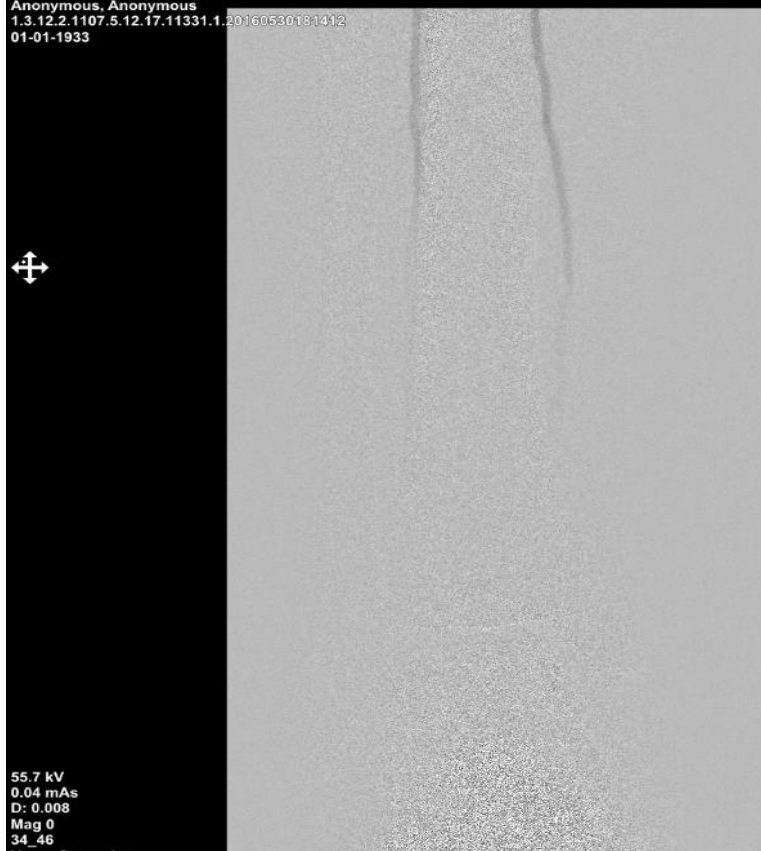

55.7 kV
0.04 mAs
D: 0.008
Mag 0
34_46
Vascu Dynamique

768 x 768
SUB
Mask#1
LUT_NAT 2
Edge 1.00
C: 86 WW: 4095
B: 3000 WC: 1600

Anterior tibial artery treatment

- Direct way



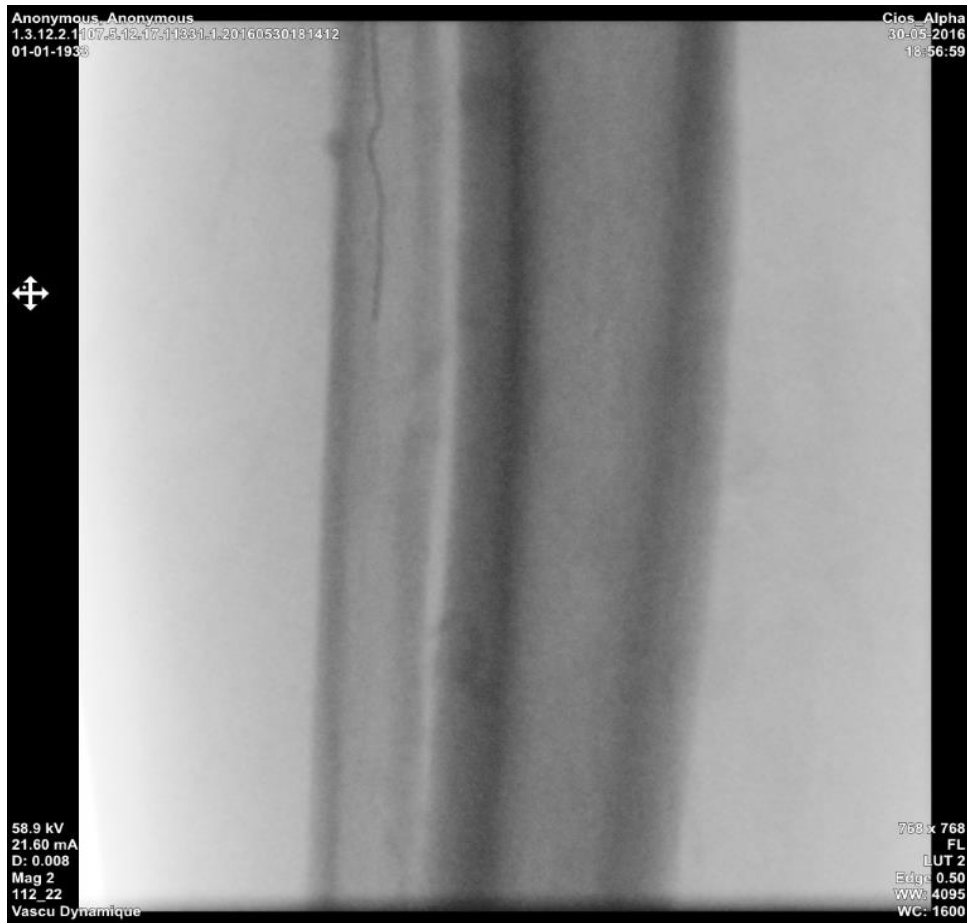

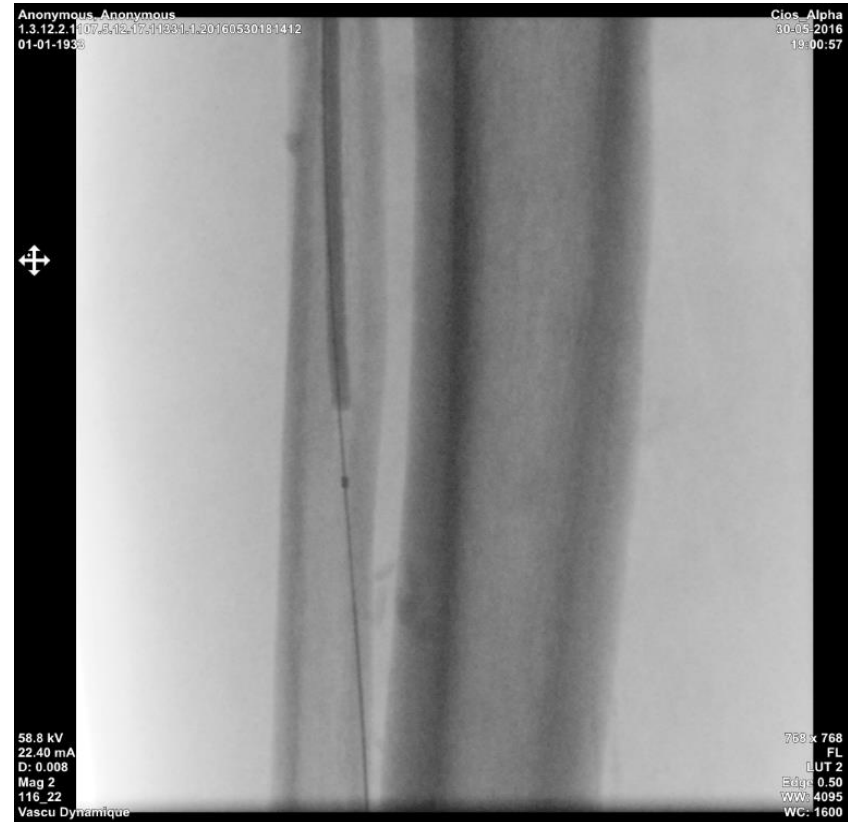

Anonymous, Anonymous
1.3.12.2.1107.5.12.17.11331.1.20160530181412
01-01-1933

Cios_Alpha
30-05-2016
19:03:30

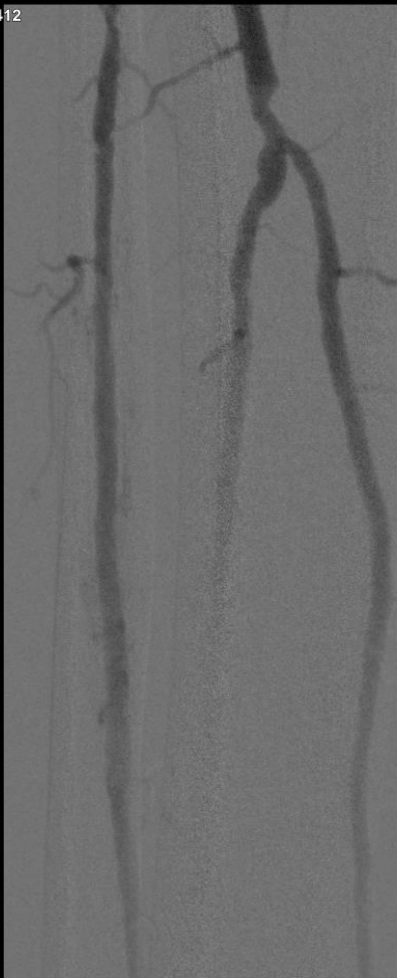

59.4 kV
0.09 mAs
D: 0.008
Mag 1
132_46
Vascu Dynamique

1024 x 1024
SUB
Mask#1
LUT_NAT 2
Edge 1.00
C: 41 WW: 4095
B: 1845 WC: 1600

Anonymous, Anonymous
1.3.12.2.1107.5.12.17.11331.1.20160530181412
01-01-1933

Cios_Alpha
30-05-2016
19:04:33



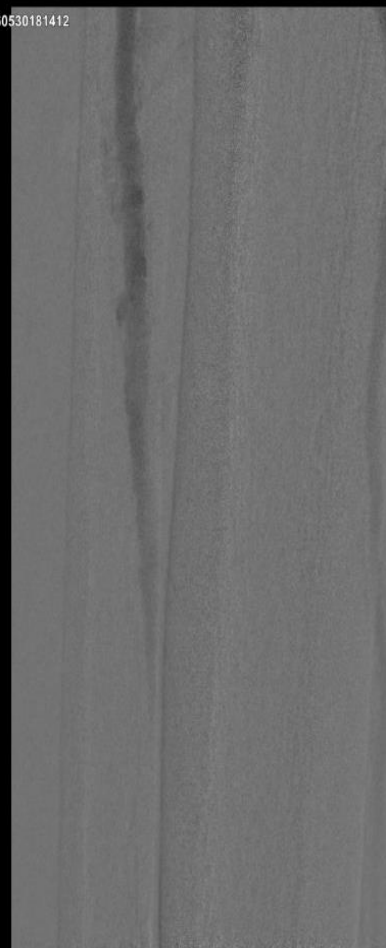

60.0 kV
0.11 mAs
D: 0.008
Mag 2
138_46
Vascu Dynamique

768 x 768
SUB
Mask#1
LUT_NAT 2
Edge 1.00
C: 41 WW: 4095
B: 1845 WC: 1600

- Collateral way



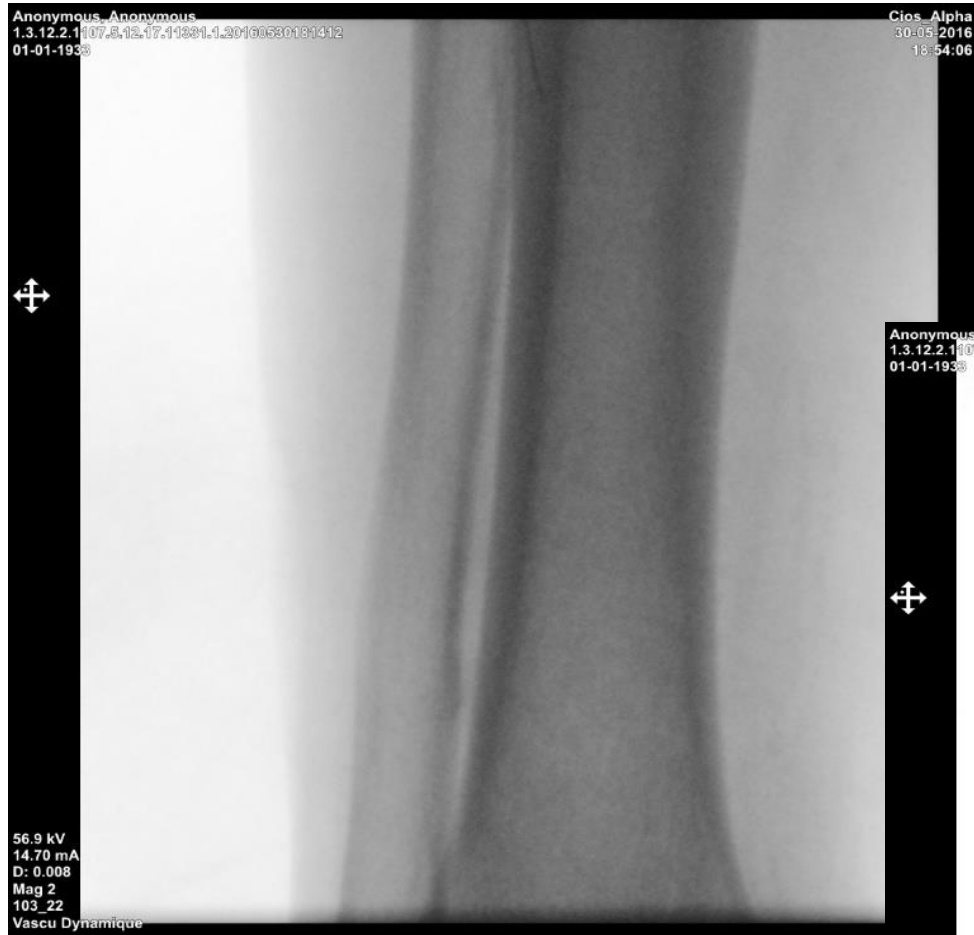

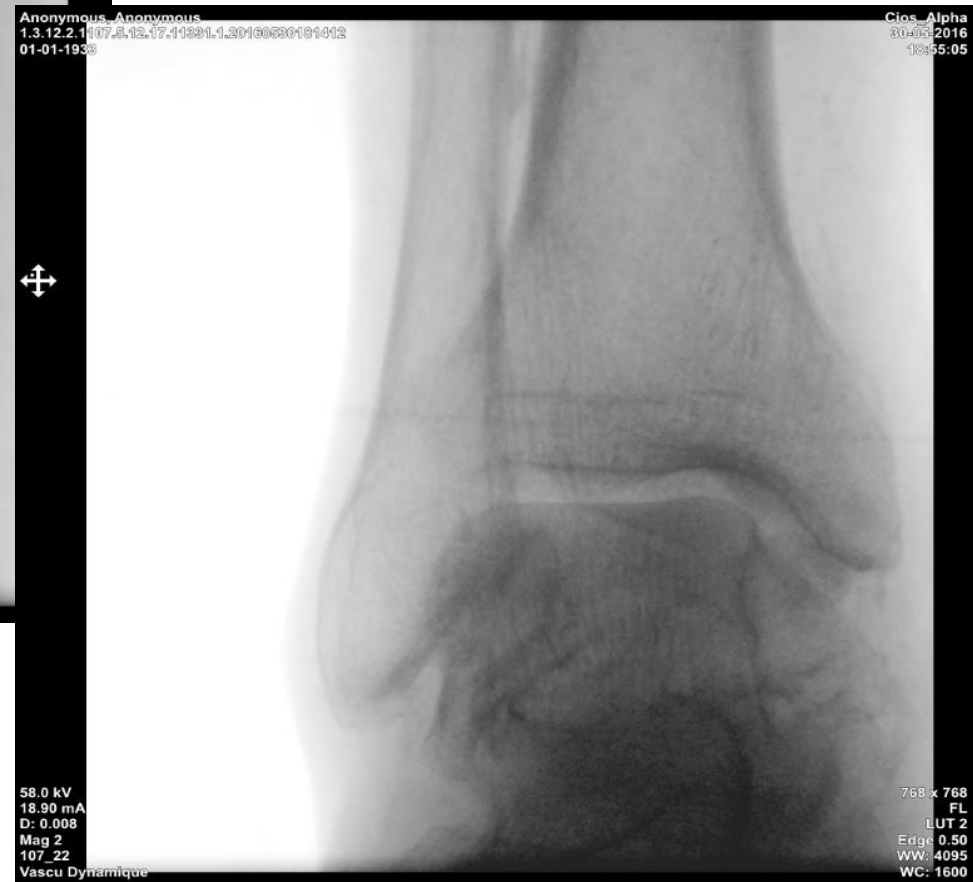

- Final result

Anonymous, Anonymous
1.3.12.2.1107.5.12.17.11331.1.20160530181412
01-01-1933



Cios_
30-0
19

59.0 kV
0.09 mAs
D: 0.008
Mag 2
143_46
Vascu Dynamique

768 x 768
SUB
Mask#1
LUT_NAT 2
Edge 1.00
C: 41 WW: 4095
B: 1845 WC: 1600



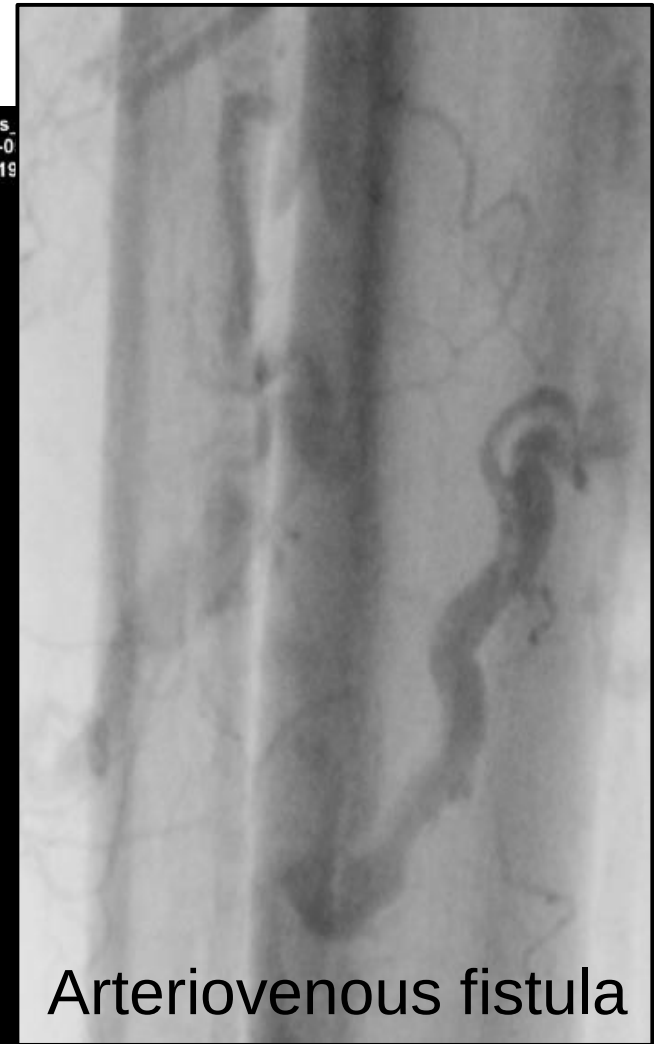

Arteriovenous fistula